

CLINICAL IMAGE

Bone marrow metastasis of glioblastoma multiforme mimicking acute myeloid leukemia

Akihito Nagata^{1,2}, Yusuke Kanemasa^{1,*}, Miyu Kikuchi³, Ryohei Otani³, Ryoji Yamada³, Toru Motoi⁴, Taichi Tamura¹, Shohei Nakamura¹, Chikako Funasaka¹, Akihiko Kageyama¹, Tatsu Shimoyama¹, Nobusada Shinoura³, Tsunekazu Hishima⁴ and Yasushi Omuro¹

¹Department of Medical Oncology, Tokyo Metropolitan Cancer and Infectious Diseases Center, Komagome Hospital, Tokyo, Japan, ²Hematology Division, Tokyo Metropolitan Cancer and Infectious Diseases Center, Komagome Hospital, Tokyo, Japan, ³Department of Neurosurgery, Tokyo Metropolitan Cancer and Infectious Diseases Center, Komagome Hospital, Tokyo, Japan, ⁴Department of Pathology, Tokyo Metropolitan Cancer and Infectious Diseases Center, Komagome Hospital, Tokyo, Japan

*Correspondence address. Department of Medical Oncology, Tokyo Metropolitan Cancer and Infectious Diseases Center Komagome Hospital, 3-18-22 Hon-komagome, Bunkyo-ku, Tokyo 1138677, Japan. Tel: +81-3-3823-2101; Fax: +81-3-3823-5433; E-mail: y-kanemasa@cick.com

Abstract

A 46-year-old female patient with glioblastoma multiforme (GBM), IDH wild type developed severe pancytopenia 5 months after postoperative chemoradiotherapy. Bone marrow aspirate showed normocellular marrow with 70.0% abnormal cells, which suggested the possibility of acute myeloid leukemia. Immunophenotypic analysis did not show any hematological lineage markers, except for cluster of differentiation 56. The results of immunohistochemical staining of glial fibrillary acidic protein and oligodendrocyte transcription Factor 2 were positive. Based on these findings, the patient was diagnosed with bone marrow metastasis from GBM. Bone marrow metastasis from GBM is rare and little is known about the morphological characteristics of bone marrow aspiration smear findings. We experienced a rare case with marrow metastasis from GBM mimicking acute myeloid leukemia.

A 46-year-old female patient with glioblastoma multiforme (GBM), IDH wild type was admitted to our hospital for postoperative chemoradiotherapy 3 weeks after craniotomy. Laboratory tests at admission did not show any significant abnormalities and the patient received concurrent radiotherapy with temozolomide as scheduled. However, severe pancytopenia was found to have rapidly progressed 5 months later (white blood cell count of $1.9 \times 10^9/L$ [neutrophils 66.5%, lymphocyte 16.5%, monocytes 8.5%, eosinophils 2.5%, basophils 0.5% and abnormal cells 0.5%], hemoglobin concentration of 10.7 g/dl

and platelet count of $60 \times 10^9/L$). Moreover, serum lactate dehydrogenase level had increased to 3271 U/L. Computed tomography revealed no abnormal findings suggesting thoracic and abdominal organ metastasis.

Bone marrow aspirate showed normocellular marrow with 70.0% abnormal cells (Fig. 1a). The abnormal cells were similar to bone marrow blasts in terms of cell size and nuclear morphology, which suggested the possibility of acute myeloid leukemia. However, the basophilic cytoplasm and cell cluster formation was distinctive. Immunophenotypic analysis did not show any

Received: April 29, 2020. Revised: May 3, 2020. Accepted: May 17, 2020

© The Author(s) 2020. Published by Oxford University Press.

This is an Open Access article distributed under the terms of the Creative Commons Attribution Non-Commercial License (<http://creativecommons.org/licenses/by-nc/4.0/>), which permits non-commercial re-use, distribution, and reproduction in any medium, provided the original work is properly cited. For commercial re-use, please contact journals.permissions@oup.com

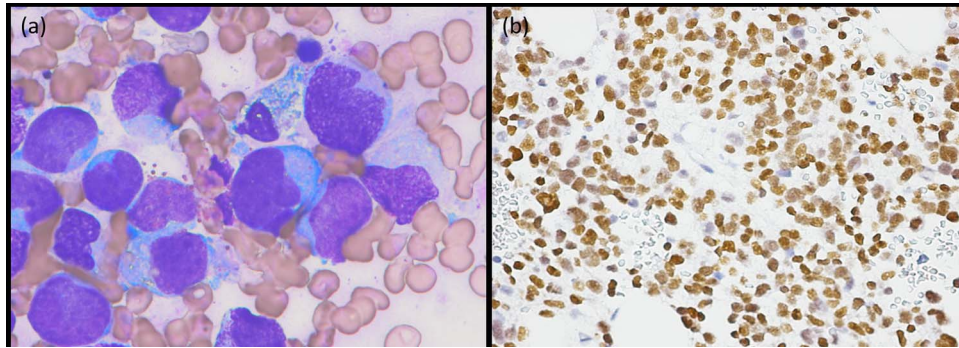

Figure 1: Bone marrow aspiration smear (a) and biopsy with immunohistochemical staining of oligodendrocyte transcription Factor 2 (b).

hematological lineage markers, except for cluster of differentiation 56. However, the results of immunohistochemical staining of glial fibrillary acidic protein and oligodendrocyte transcription Factor 2 (Fig. 1b) were positive. Based on these findings, the patient was diagnosed with bone marrow metastasis from GBM. She received the best supportive care and died 1 month after diagnosis.

The incidence rate of extracranial metastasis of GBM has been reported to be 0.4–0.5% [1]. Although radiotherapy and surgery may facilitate tumor dissemination and lead to extracranial metastasis, exact mechanism remains unclear [2]. Only 16 cases of bone marrow metastasis from GBM have been reported in the literature and little is known about the morphological characteristics of bone marrow aspiration smear findings [3]. Although bone marrow metastasis of GBM is extremely rare, physicians should consider the possibility when progressive cytopenia exists.

CONFLICT OF INTEREST

None.

FUNDING

There were no sources of funding.

ETHICAL APPROVAL

The protocol for this study was approved by the Institutional Ethics Review Board of our hospital.

CONSENT

Written informed consent for publication was obtained from the patient's family.

GUARANTOR

Yusuke Kanemasa.

ACKNOWLEDGMENTS

The authors would like to thank the nursing staff at Tokyo Metropolitan Cancer and Infectious Diseases Center Komagome Hospital for their excellent patient care.

REFERENCES

1. Simonetti G, Silvani A, Fariselli L, Hottinger AF, Pesce GA, Prada F, et al. Extra central nervous system metastases from glioblastoma: a new possible trigger event? *Neurol Sci* 2017;**38**:1873–5.
2. Piccirilli M, Brunetto GM, Rocchi G, Giangaspero F, Salvati M. Extra central nervous system metastases from cerebral glioblastoma multiforme in elderly patients. Clinicopathological remarks on our series of seven cases and critical review of the literature. *Tumori* 2008;**94**:40–51.
3. Didelot A, Taillandier L, Grignon Y, Vespignani H, Beauchesne P. Concomitant bone marrow metastasis of a glioblastoma multiforme revealed at the diagnosis. *Acta Neurochir* 2006;**148**:997–1000.