

Association between intracranial aneurysm and Meningiomas: an integrative Survival analysis with identification of prognostic factors

Matheus Rodrigues de Souza, Caroline Ferreira Fagundes, Nicollas Nunes Rabelo, Manoel Jacobsen Teixeira, Eberval Gadelha Figueiredo

PII:	S0303-8467(20)30471-6
DOI:	https://doi.org/10.1016/j.clineuro.2020.106128
Reference:	CLINEU 106128
To oppose in:	Clinical Neurology and Neuropyrapry
To appear in:	Clinical Neurology and Neurosurgery
Received Date:	28 April 2020
Revised Date:	6 July 2020
Accepted Date:	30 July 2020

Please cite this article as: de Souza MR, Fagundes CF, Rabelo NN, Teixeira MJ, Figueiredo EG, Association between intracranial aneurysm and Meningiomas: an integrative Survival analysis with identification of prognostic factors, *Clinical Neurology and Neurosurgery* (2020), doi: https://doi.org/10.1016/j.clineuro.2020.106128

This is a PDF file of an article that has undergone enhancements after acceptance, such as the addition of a cover page and metadata, and formatting for readability, but it is not yet the definitive version of record. This version will undergo additional copyediting, typesetting and review before it is published in its final form, but we are providing this version to give early visibility of the article. Please note that, during the production process, errors may be discovered which could affect the content, and all legal disclaimers that apply to the journal pertain.

© 2020 Published by Elsevier.

# Association between intracranial aneurysm and Meningiomas: an integrative Survival analysis with identification of prognostic factors

### Matheus Rodrigues de Souza<sup>a,</sup> Caroline Ferreira Fagundes<sup>a,</sup> Nicollas Nunes Rabelo MD<sup>b,</sup> Manoel Jacobsen Teixeira, MD, PhD<sup>c,</sup> Eberval Gadelha Figueiredo, MD, PhD<sup>c</sup>

<sup>a</sup>Mato Grosso State University, Mato Grosso. Tancredo Neves avenue, 1095. Cáceres, State of Mato Grosso, Brazil. Zipcode: 78200-000.

<sup>b</sup>Department of Neurosurgery, Santa Casa Hospital. Saudade avenue, 456. Ribeirão Preto, State of São Paulo, Brazil. Zipcode: 14085-000.

Department of Neurosurgery, Clinical Hospital. São Paulo University, USP, São Paulo; Brazil

### \*Corresponding Author:

Eberval Gadelha Figueiredo, MD, Phd

Neurosurgery Department, University of São Paulo, Brazil

Rua Eneas Aguiar, 255, São Paulo, Brazil. Zip code: 05403-010. E-mail: ebgadelha@yahoo.com

### Highlights:

- Association between Meningioma and intracranial aneurysms (IA) is uncommon 0.7%–7,7%;
- We sought the literature in order to study prognostic factors associated with this occurrence;
- 77.9% of Aneurysms were ipsilateral of the tumor; 25.97% exclusively (SAH)
- Aneurysm rupture was associated with a worse patient prognosis;
- Unruptured aneurysms and treatment were protective independent factors for OS.

### ABSTRACT

**OBJECTIVE:** To analyze prognostic factors in clinical association between intracranial aneurysm (IA) and meningioma. Prognostic factors on overall survival (OS) were evaluated.

**METHODS**: <u>We selected articles, published from</u> January 1944 to December 2018 <u>on</u> <u>the</u> Medical databases (*Web of Sciences, Medline* and *EMBASE*) and included case series and reports. Clinical information was obtained and variables associated with the primary outcome of 27-mo survival were identified through Cox regression models.

**RESULTS:** The study evaluated 77 patients. Female represented 76.6% (n=59), a ratio of 3.27 female: 1 male. The age range was 7 to 84 years old, with an average of 54.74 (SD: 14.30). Age and sex were not significant <u>statistically different between the two</u> <u>groups</u> for overall survival (OS) (log-rank P=0.806), (log-rank P=0.983) respectively. 77.9% (n=60) were ipsilateral, the same side was 4 times more common in univariate analysis (P=0.052; 95% CI, 0.924-17.319). Most aneurysms were detected in the internal carotid artery, 29.87%. In Clinical data, 62.33% (n = 48) had exclusive tumor symptoms, while 25.97% (n=20) presented exclusively subarachnoid hemorrhage (SAH). In multivariate analysis, although there is an independent protective factor for those who did not have SAH (HR; 0.099; CI; 0.010-0.986; P=0.049) and the treatment is an independent predictor for OS (HR, 42.096; CI, 4.270-415.056; P=0.01).

**CONCLUSION:** This is the first study to approach this association. This is not just an occasional finding, but it seems to have a shared pathophysiology. Unruptured aneurysms and treatment modality were protective independent factors for OS. Prospective studies are warranted to provide definitive answers.

**KEY-WORDS**: Brain tumor; Intracranial aneurysm; Meningioma; Prognostic factor; Survival analysis

### Introduction

Coexistence of primary intracranial tumor (IT) associated with intracranial aneurysms (IA) is a relatively common phenomenon.<sup>14,29</sup> Previous studies have shown that the incidence of this association is estimated to be 0.7%–7,7%.<sup>8,11,14,18,26,28,29</sup> IA is associated with several types of ITs. Meningioma is the most common tumor associated

with IAs <sup>8,14,29</sup>, following by pituitary adenoma<sup>28</sup>, glioma, vestibular schwannoma, lipoma, metastatic tumor, arachnoid cyst, Rathke's cleft cyst, craniopharyngioma, lymphoma, dermoid cyst and epidermoid cyst. <sup>11,14,18,26</sup> With advancements in diagnostic technologies, both ITs and unruptured IAs have been identified more often. Therefore, the reported incidences of both are higher in the recent literature. <sup>28,34,37</sup>

However, how this association may impact on the final outcome remains unclear. <sup>18,24,29,37</sup> In the current literature only one study have evaluated survival and risk factors in gliomas.<sup>24</sup> There are no studies in the literature that systematically reviewed and analyzed the impact of this association on the final clinical outcome. Therefore, in this paper we sought to perform a systematic review and a survival analysis in order to assess the influence of prognostic factors on overall survival (OS) of patients harboring IAs associated with intracranial meningiomas.

#### Methods

### **Literature Search**

We performed Sistematic Review, <u>performing PRISMA protocol.</u> Was peformed search on the *Web of Sciences, Medline*, and *EMBASE* databases for case series, case reports, randomized studies, systematic reviews on the topic that presented reports of this association between IAs and meningiomas published in English, Portuguese and Spanish between January 1944 December 2018. The following key words were used: "aneurysm", "associated", "coexisting", "meningioma" with different forms of spelling (e.g. tumor and tumour, coexisting and co-existing, coexistence and co-existence). The keywords were searched in "all fields" modality. Studies were independently evaluated for inclusion criteria by 2 authors. In cases of disagreement, a third and fourth author made the final decision.

### **Study Selection**

Clinical cases, case series, randomized studies or systematic reviews with histologically-proven benign meningioma cases associated with IAs with image proof were included in our review. Individuals of any age were included. Studies without individual patient-level data were excluded. Papers were carefully scanned for

duplications. If duplications occurred, the most recent description was selected. To identify other relevant studies, we scanned reference lists from identified studies and reviewed articles. Authors would be contacted if any further information was needed.

### **Data Abstraction**

Information such as gender and age, location of the aneurysm, tumor, clinical picture, relative laterality of the tumor and the aneurysm, proposed treatment of both, outcome and the follow-up time. The mean follow-up was 27 months and was used as an endpoint for OS.

#### **Statistical Analysis**

For descriptive purposes, categorical variables were presented through relative and absolute frequencies. Normally distributed continuous data were presented as mean and standard deviations and, otherwise, by median and quartiles.

Potential predictors of survival were identified through the Kaplan-Meier method, using the Log-rank (Mantel-Cox) test to compare the survival functions, when it was statistically significant, it was also performed the Breslow and Tarone-Ware test. Continuous variables were analyzed through a univariate Cox regression. The variables considered for inclusion on the multivariable Cox regression model were age, gender, relative laterality, presence of subarachnoid hemorrhage, treatment of tumor and treatment of aneurysm.

Results were presented through hazard ratios (HR) and 95% confidence intervals (CI). All tests were 2-sided and final *P* values under .05 were considered to be statistically significant. All analyses were conducted with the Statistical Package for Social Sciences (*IBM SPSS Statistics for Windows, version 20.0.; IBM, Armonk, New York*) software.

#### Results

The research flowchart and literature screening is presented in Figure 1. Seventyseven cases were retrieved from 24 articles.<sup>2,4,20–22,25,27,30–34,5,35,36,38,41,8,9,13–17</sup>

#### Patients characteristics

76.6% (n=59) of the patients were female and 23.4% male (n=18), representing a ratio of 3.27: 1 from women to men, with statistically significant difference (p <0.05 CI:

1.67 - 1.86). The age was between 7 and 84 years old, with an average of 54.74 (SD: 14.30). There is a peak incidence between 50-55 years old, with patients in this age range representing 17.9% of the sample. In addition, the incidence between different age groups follows a normal distribution, as shown in Figure 2. Univariate analysis showed that age was not significant statistically for OS (log-rank P=0.806) and gender had no statistical significance for OS (log-rank P=0.983).

### Tumor and aneurysm localization

Regarding the laterality between the location of tumor and aneurysm, 77.9% (n=60) of both lesions occurred at the same side. A significant difference between the ipsi and contralateral groups was demonstrated by the Test t (p=0.00 CI: 1.126-1.315). Univariate analysis showed that this relationship has no statistical significance for OS (log-rank P=0.300), and the Odds Ratio for side showed that it is 4 times more common to the aneurysm occur at the same side of meningioma, although no statistics statistically significant (P=0.052; 95% CI, 0.924-17.319).

Most aneurysms were detected in the internal carotid artery (ICA), 29.87% (n=23), the anterior communicating artery (ACoA) 22.07% (n=17) and the posterior communicating artery (PCoA), 16.88% (n=13). Multiple aneurysms were also found, 14.28% (n=11). The detailed description of the individual location of each case is described in Table 1.

Regarding the location of the tumor, meningiomas of the frontal region were the most frequent, present in 15.47% (n=13), which included frontal parasagital, fronto-basal, fronto-polar and fronto-temporal. Olfactory groove meningiomas represented 14.28% (n=11) of the sample, followed by sphenoid wing 10.38% (n=8). Multiple and tentorial meningiomas were present in 6.49% (n=5) each.

#### Clinical data

Forty-eight patients (62.33%) presented only symptoms related to the tumor, while 25.97% (n=20) had exclusively SAH. In two cases, the symptoms were associated. Univariate analysis showed a statistically significant difference in OS in patients with SAH, who had an average survival of 28.89 months, while those who did not present SAH had survival of 179.37 months (log rank P=0.017, Breslow P=0.008, Tarone-Ware P=0.010). However, in multivariate analysis, there is an independent protective factor for

those who did not have SAH, as described at Table 2 (HR; 0.099; CI; 0.010-0.986; P=0.049). A survival function comparing the two groups is presented in Figure 3.

#### Treatment

Complete or partial removal was performed in 64 of 77 patients. In 7 cases, no treatment was performed and in 6 cases the treatment has not been described. The univariate analysis showed that surgery for the tumor is statistically significant for OS (log-rank P=0.00; Breslow P=0,000; Tarone-Ware P=0.000). The estimated survival time for treated patients was 167.85 months (CI, 135.9-188.0) and for the untreated was 15.06 (CI, 0.053-30.067). Multivariate analysis showed that treatment is an independent predictor for OS (HR, 42.096; CI, 4.270-415.056; P=0.01) (Table 2). The survival function comparing the two groups is presented in Figure 4.

Regarding the aneurysm, in 31.16% (n=24) no treatment was carried out. 41.6% (n=32) were clipped, 14.3% (n=11) of the patients received endovascular treatment, 9.1% (n=7) received other types of treatment such as balloon occlusion, coating and carotid ligature.

Univariate analysis showed no statistically significant difference between treatment types (log-rank P=0.877) for OS. When considering whether or not treatment was performed, univariate analysis showed that it is statistically significant for OS (log-rank P=0.029, Breslow P=0.025; Tarone-Ware P=0.027). Cox regression analysis revealed that it was not an independent prognostic factor for OS, as described at Table 2. (HR, 7.881; CI, 0.876-70.880; P=0.065)

#### Discussion

The association between meningioma and aneurysms is a rare event and usually with incidentally diagnosed.<sup>24,30,41</sup> It is estimated that there are several underdiagnosed cases, considering that in practice it is not the rule to request angiographic imaging exams in patients with diagnosis of brain tumors. <sup>35</sup>

This study corroborates this fact by presenting that in most cases the symptomatology is caused by the tumor and not by the aneurysm. There are no consensus or studies demonstrating a clear and definitive association between brain tumors and aneurysm development, although this study showed a statistically significant difference

in the presence of ipsilateral aneurysm. The study by Niu et al.<sup>24</sup> that described prognostic factors in the association between gliomas and aneurysms also describes that most of these (80.3%) were ipsilateral to the tumor. Similarly, Fisher et al.<sup>11</sup> showed a pronounced proximity of the aneurysm location in the feeding arteries and or adjacent to the tumor capsule. The local relationship of aneurysms associated with meningiomas, especially when the aneurysm is situated on a tumor feeding artery adherent to or within the tumor required a discussion about hemodynamic factors.<sup>29</sup> Tachikawa et al. reported a case in which an aneurysm, located on a tumor feeding artery disappeared after tumor resection. They hypothesized that, due to the tumor removal, feeding vessel hemodynamics changed and the aneurysm obliterated spontaneously.<sup>34</sup>

These findings corroborate the non-occasional occurrence of this event and a possible relationship between them. Andrews at al. suggest that in malignant tumors there may be an invasion of tumor cells into the vessel wall, which may explain the possible instability of the wall and the consequent development of the aneurysm. <sup>3</sup>

Nevertheless, better understanding over the hemodynamic factors involved in this association is still needed.<sup>29</sup> Regarding gender, there was a significant predominance for females in both meningiomas and IAs, which may corroborate the hypothesis of a possible hormone-mediated development in both pathologies, given the reports of the influence of estrogen on these conditions. Interaction with progesterone may be modulated via alteration in the ratio of PR-A to PR-B expression, and higher PR-A expression may result in reduced progestin responsiveness.<sup>12</sup> The PRA isoform has been shown to diminish the response of ERs to their ligands.<sup>1,12,28,30</sup> In addition, genetic studies also support the hypothesis that this association is not occasional. Some mutations or loss of gene expression for both pathologies were found at the same loci, for example 1p36.2-p34, 11q13 and 17p13.1.<sup>6,39,40</sup>

The present study describes the impact of aneurysm rupture on overall survival. This occurrence was an obvious independent predictor for survival. This fact should draw attention to the urgency of the proper management of these patients, who in themselves already have factors that may contribute to increased intracranial pressure due to the presence of the tumor.<sup>7,10,19</sup> Regarding treatment, most patients had tumor-related symptoms and surgical treatment subsequent to diagnosis showed an impact on overall survival, however, one should take into account the patient's previous conditions, surgical indications, and prognostic factors.<sup>6,23</sup>

Neurosurgical treatment for meningiomas resulted in a significant impact on overall survival. However, we emphasize that data such as the size of the aneurysm, its rupture or not and the presence of clinical comorbidities must be taken into account in the decision making process.

In one third of the sample, the diagnosed aneurysms were not treated. In cases in which conservative treatment is chosen, we recommend the follow-up of these patients with imaging studies to evaluate the evolution of the aneurysm, as well as future indications of surgery.

A frequent question that follows the diagnosis of an aneurysm associated with tumor is when to treat the asymptomatic aneurysm. A trend towards conservative treatment was observed when small aneurysms contralateral to the tumor or those ipsilateral, also of reduced size, that did not interfere with tumor resection, were found. When ipsilateral and symptomatic or large aneurysms are found, there is a preference for the initial treatment of the aneurysm, either surgically or endovascularly. The endovascular approach is an interesting alternative for aneurysms located close to the tumor. Unfortunately, only the minority of authors describes the sequence of treatment for each of the lesions.

Given that in the last 6 decades there has been an evolution in endovascular techniques as well as the development and microsurgical refinements, the present study does not intend to make inferences about the best therapeutic choice for aneurysm treatment. Moreover, this is still a controversial topic in the literature, which needs further studies regarding isolated aneurysms as well as associated with intracranial tumors.

Finally, we believe that it is not yet possible to recommend, based on the literature evidence, a vascular study before the treatment for all patients with meningiomas. The literature describes an incidence of this association that varies between 0.7% to 7.7%. However, the actual incidence may be even higher, due to the lack of pre-operative vascular studies in most cases.

<u>Prospective cohort studies are necessary to provide better data and propose</u> <u>management protocols for diagnosis of both lesions.</u> One important aspect is to identify <u>subgroup of patients with meningeomas that might benefit from vascular image study.</u>

#### Study Limitations

This study performed an integrated survival analysis in patients who had aneurysms associated with meningiomas. However, the study has some limitations. First, all articles were series or case reports and all limitations regarding retrospective study may be applied. In addition, several studies incompletely described patients' follow-up and some outcome data were missing. These cases were used in the study only to describe epidemiological factors and those that completely presented follow-up time and outcome data were used to perform survival analysis. In addition, over the years there has been the development and improvement of endovascular techniques, as well as microsurgery, which directly impacts the prognosis of patients. Thus, the present study may contribute to the future, in association with subsequent report of additional cases, to propose an algorithm for the best management strategy for patients with this association.

### Conclusion

The present study shows that intrinsic and extrinsic clinical factors influence as prognostic factors for OS on association between meningioma patients and intracranial aneurysm. Their predominance occurrence it is proximal and ipsilateral aneurysm to the tumor. SAH and tumor surgical resection were independent prognostic factors for OS.

Funding: No funding was received for this research.

**Conflict of Interest**: All authors certify that they have no affiliations with or involvement in any organization or entity with any financial interest (such as honoraria; educational grants; participation in speakers' bureaus; membership, employment, consultancies, stock ownership, or other equity interest; and expert testimony or patent-licensing arrangements), or non-financial interest (such as personal or professional relationships, affiliations, knowledge or beliefs) in the subject matter or materials discussed in this manuscript.

Ethical approval: For this type of study formal consent is not required

**Informed consent**: This article does not contain any studies with human participants performed by any of the authors.

#### Disclosure

The authors have no personal, financial, or institutional interest in any of the drugs, materials, or devices described in this article.

I, Prof. Dr. Eberval G. Figueiredo, certify that this manuscript is a unique submission and is not being considered for publication, with any other source in any medium.

#### Conflict of interest: No conflict

Financial: No financial support

#### Originality

I, Prof. Dr. Eberval G. Figueiredo, certify that this manuscript is a unique submission and is not being considered for publication, with any other source in any medium.

### References

- Acqui M, Ferrante L, Fraioli B, Cosentino F, Fortuna A, Mastronardi L: Association between intracranial aneurysms and pituitary adenomas. Aetiopathogenetic hypotheses. Neurochirurgia (Stuttg) 30:177–181, 1987
- Alnaami I, Ho P, Lu J-Q, Wheatley B: Case Report: Meningioma with Intratumoural Haemorrhage Secondary to Ruptured Distal Anterior Cerebral Artery Aneurysm. Open Neuroimag J 7:32–34, 2013
- Andrews BT, Raffel C, Rosegay H: Subarachnoid Hemorrhage from a Peripheral Intracranial Aneurysm Associated with Malignant Glioma: Report Case. Neurosurgery 14:645–649, 1985
- 4. Arseni C, Maretsis M: Meningioma associated with intracranial aneurysm or cerebral thrombosis. Neurochirurgia (Stuttg) 16:131–137, 1973
- Bloomgarden GM, Byrne TN, Spencer DD, Heafner MD: Meningioma Associated with Aneurysm and Subarachnoid Hemorrhage: Case Report and Review of the Literature. Neurosurgery 20:24–26, 1987
- Chohan MO, Ryan CT, Singh R, Lanning RM, Reiner AS, Rosenblum MK, et al: Predictors of Treatment Response and Survival Outcomes in Meningioma Recurrence with Atypical or Anaplastic Histology. Neurosurgery 0:37–42, 2017
- Daly AF, Tichomirowa MA, Beckers A: The epidemiology and genetics of pituitary adenomas. Best Pract Res Clin Endocrinol Metab 23:543–554, 2009
- de Eulate-Beramendi SA, Alvarez-Vega MA, Gutierrez-Morales JC, Lopez-Garcia
   A: Meningioma associated with brain aneurysm: Report of two cases. Turk
   Neurosurg 27:321–323, 2016
- Dolenc V V., Pregelj R, Slokan S, Škrbec M: Anterior communicating artery aneurysm associated with tuberculum sellae meningioma - Case report. Neurol Med Chir (Tokyo) 38:485–488, 1998
- Farrell WE, Clayton RN: Molecular pathogenesis of Pituitary Tumors. Front Neuroendocrinol 21:174–198, 2000
- 11. Fischer BR, Palkovic S, Holling M, Niederstadt T, Jeibmann A, Wassmann H: Coexistence of cerebral aneurysm and meningioma-Pure accident? **Clin Neurol**

### Neurosurg 111:647-654, 2009

- Harrod CG, Batjer HH, Bendok BR: Deficiencies in estrogen-mediated regulation of cerebrovascular homeostasis may contribute to an increased risk of cerebral aneurysm pathogenesis and rupture in menopausal and postmenopausal women. Med Hypotheses 66:736–756, 2006
- Javadpour M, Khan AD, Jenkinson MD, Foy PM, Nahser HC: Cerebral aneurysm associated with an intracranial tumour: Staged endovascular and surgical treatment in two cases. Br J Neurosurg 18:280–284, 2004
- Javalkar V, Guthikonda B, Vannemreddy P, Nanda A: Association of meningioma and intracranial aneurysm: Report of five cases and review of literature. Neurol India 57:772–776, 2009
- 15. JIMENEZ JP, GOREE JA, PARKER JC: AN UNUSUAL ASSOCIATION OF MULTIPLE MENINGIOMAS, INTRACRANIAL ANEURYSM, AND CEREBROVASCULAR ATHEROSCLEROSIS IN TWO YOUNG WOMEN. Emerg Infect Dis 11:951–953, 2005
- Kanamori M, Tomita T, Sasaki T, Murakami K, Takahashi N, Kakehata S, et al: Subarachnoid hemorrhage in a patient with a meningioma and an unruptured aneurysm - Case report. Neurol Med Chir (Tokyo) 53:343–346, 2013
- Kandel E, Ludkovskaya I, Dobjansky N: Aneurysm inside meningioma. Acta Neurochir (Wien) 81:72–76, 1986
- Kim YH, Lee YJ, Han JH, Ahn S, Lee J, Kim JH, et al: Association of intracranial aneurysms and meningiomas: A case-control study. J Neurosurg 123:357–361, 2015
- Kohler BA, Ward E, McCarthy BJ, Schymura MJ, Ries LAG, Eheman C, et al: Annual Report to the Nation on the Status of Cancer, 1975–2007, Featuring Tumors of the Brain and Other Nervous System. J Natl Cancer Inst 103:714–736, 2011
- LEVIN P, GROS SW: Meningioma and Aneurysm in the Same Patient. Arch Neurol 15:629–632, 1996
- 21. Licata C, Pasqualin A, Freschini A, Barone G, Da Pian R: Management of

Associated Primary Cerebral Neoplasms and Vascular Malformations: Acta Neurochir (Wien) 82:28–38, 1986

- 22. Maekawa H, Tanaka M, Handeishi H: Middle meningeal artery aneurysm associated with meningioma. Acta Neurochir 151:1167–1168, 2009
- Mortini P, Losa M, Barzaghi R, Boari N, Giovanelli M: Results of transsphenoidal surgery in a large series of patients with pituitary adenoma. Neurosurgery 56:1222–1233, 2005
- 24. Niu X, Wang T, Li J, Niu L, Yang Y, Wang X, et al: An Integrative Survival Analysis with Identification of Prognostic Factors in the Patients with Coexisting Glioma and Intracranial Aneurysm. World Neurosurg 111:e592–e600, 2018
- Ogino M, Nakatsukasa M, Nakagawa T, Murase I: Ruptured anterior communicating artery aneurysm encased in a tuberculum sellae meningioma. J Neurosurg 91:871–874, 1999
- Oh MC, Kim EH, Kim SH: Coexistence of intracranial aneurysm in 800 patients with surgically confirmed pituitary adenoma: Clinical article. J Neurosurg 116:942–947, 2012
- OKAMURA T, WATANAB Y, AMEDA H, AOKI H, KUROKAWA K: Coexistence of Brain Tumors and Cerebral Aneurysms -Clinical Considerations from Eight Cases. Neurol Med Chir 21:601–608, 1981
- Pant B, Arita K, Kurisu K, Tominaga A, Eguchi K, Uozumi T: Incidence of intracranial aneurysm associated with pituitary adenoma. Neurosurg Rev 20:13– 17, 1997
- 29. Pia HW, Obrador S, Martin JG: Association of brain tumours and arterial intracranial aneurysms. Acta Neurochir (Wien) 27:189–204, 1972
- Pravdenkova S, Al-Mefty O, Sawyer J, Husain M: Progesterone and estrogen receptors: Opposing prognostic indicators in meningiomas. J Neurosurg 105:163– 173, 2006
- Probst Ch.: Koinzidenz Von Arteriellem Aneurysma Und Meningeom: Kasuistischer Beitrag. Neurochirurgia (Stuttg) 23:197–202, 1980

- 32. Raskind R, FACS, FICS, DAB: An intracranial arterial aneurysm associated with a recurrent meningioma. Report of a case. J Neurosurg 23:622–625, 1965
- SIMÕES CSDM, RIFF PE, AISEN J: Meningeoma associado a aneurisma. Arq Neuropsiquiatr 49:471–474, 1991
- Tachikawa T, Adachi J ichi, Nishikawa R, Matsutani M: An anterior ethmoidal artery aneurysm associated with an olfactory groove meningioma: Case illustration. J Neurosurg 97:1479, 2002
- Takeda N, Nishihara M, Yamanishi S, Kidoguchi K, Hashimoto K: Strategy for patients with co-existence of meningioma and intracerebral aneurysm, especially unruptured aneurysm (–seven cases and review of the literature–). J Clin Neurosci 45:236–242, 2017
- Tancioni F, Egitto M, Tartara F: Aneurysm occurring within a m eningioma: case report. Br J Neurosurg 12:588–591, 1998
- Von Spreckelsen N, Liebig T, Goldbrunner R, Krischek B: Aneurysms Encased in Meningiomas: A Case Report and Review of the Literature. J Neurol Surgery, Part A Cent Eur Neurosurg 78:99–102, 2017
- 38. Waqas M, Hadi YB, Ujjan B, Javed G: Clinoidal meningioma associated with an internal carotid artery aneurysm. **BMJ Case Rep 2015**:2014–2016, 2015
- Yang MY, Chen C, Shen CC: Cavernous aneurysm and pituitary adenoma: Management of dual intrasellar lesions. J Clin Neurosci 12:477–481, 2005
- 40. Yu K, Herwadkar A, Kearney T, Gnanalingham KK: Pituitary adenoma and incidental superior hypophyseal aneurysm. **Br J Neurosurg 25**:432–433, 2011
- Zhong Z, Y S, D L, Q S, L. B: Surgical treatment of brain tumor coexisted with intracranial aneurysm—case series and review of the literature. Neurosurg Rev 36:2013

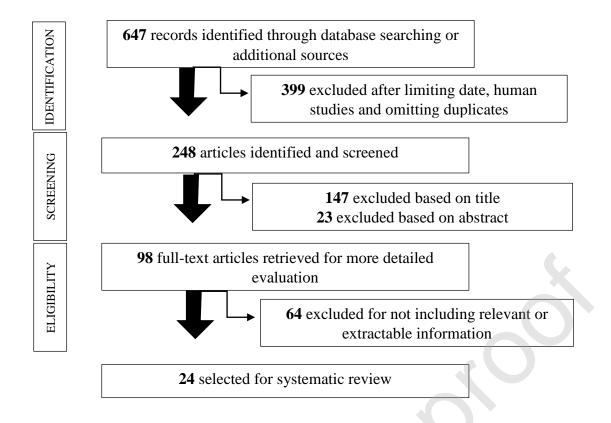

Figure 1. The flow diagram of literature search and screening.

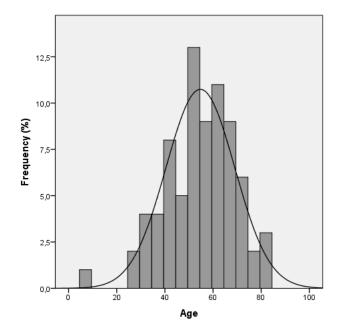

**Figure 2.** Histogram of age distribution of patients with aneurysm-associated meningiomas, presenting a normal distribution

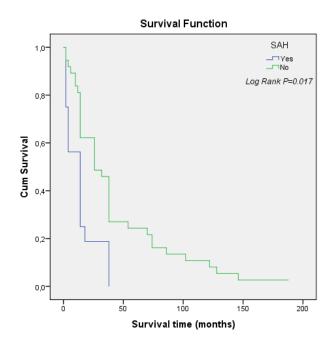

**Figure 3.** Relationship between presence or absence of SAH and survival outcome in case of meningiomas

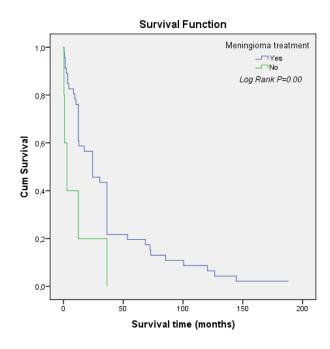

Figure 4. Relationship between tumor treatment and survival outcome in case of meningiomas.

Author	Se x	Ag e	Sym p			Location		Tre	eatment	Outcom e	Time of	
			•		Ips i	Tumor	Aneurys m	Aneurysm	Tumor		Symp *	Follow- up*
			A	1	1	Sphenoid	Mult.	Aneurysm	Partial			up
Love et at, 1963 Pecker et al,	F	48	-	+	+	-	ICA	Ligature	Removal	Alive		
1965 Raskind et al,	F	57	-	-	+	groove Fronto-	AcoA	Clipping	Removal	Alive		3
965 Levin et al,	М	44	-	+	+	polar	ACA	None	Removal	Alive	4	20
966	М	51	-	+	-	Frontal Fronto-	AcoA	NA	Removal	Death	180	8
imenez et al,	М	67	-	+	+		MCA	None	Removal Partial	Alive	24	12
.971	F	28	-	+	+	Mult	ICA	Clipping	Removal	Death	24	0,1
Arseni et al,	М	44	-	+	+	Mult Sphenoid	ICA	Clipping	Removal	Alive	192	12
.973	М	30	-	+	-	wing Olfactory	BA	None	Removal	Death	36	84
Handa et al,	М	37	-	+	+	5	AcoA	None	Removal	Alive	0,8	12
976 Probst et al,	F	39	+	+	+	basal	Mult	None	Removal	Alive		
1980 Okamura et al,	М	30	-	+	-	Tentorial	Mult	Clipping	Removal Partial	Alive	1	3
1981	F	33	-	+	+	Falx	ICA	Coating	Removal	Alive	12	12
	F	54	-	+	+	Frontal Olfactory	ICA Bi	Clipping	Removal	Alive		
	F	35	-	+	+	groove	ICA	None	Removal	Alive	8	1
Punto et al,	F	65	+	-	+	Sellar	PCoA	Clipping	Removal	Alive		
984 .icata et al,	F	26	-	+	+	Mult. Posterior	NA	Wrapping	Removal	Alive		36
986	F	52	+	-	+	Fossa Frontal	AcoA	None	None	Death		0,1
	F	67	+	-	+	parasagital	AcoA Mult. AcoA, AchorA, MCA,	Clipping	Removal	Alive	5	12
	F	71	+	-	+	Frontal Sphenoid	ICA	None	None	Death	1	1,7
	F	62	-	+	+		ICA	Wrapping	Removal Partial	Alive		120
	М	68	Ē	+	-	Sellar Posterior	ICA	None	Removal	Alive		10
Kandel et al,	М	60	+	-	+	Fossa Fronto-	AcoA	None	None Partial	Death	0,3	0,2
.986 Bloomgarden et	F	7	-	+	+	temporal Cavernous	MCA	Removal	Removal	Alive	0,5	72
l, 1987 Plangger et al,	F	65	+	-	+	sinus Olfactory	ICA	None	Removal	Alive	0,5	1,5
.987 Delfinei et al,	F	53	-	+	+	groove Olfactory	PericalA	Coating	Removal	NA		
.990	F	61	-	+	-	groove Olfactory	ICA	Clipping	Removal	Alive		144
	F	53	-	+	-	groove Fronto-	ICA	Clipping	Removal	Alive		72
Simoes et al,	F	68	-	+	+	Olfactory	ICA	None	Removal	Alive		8
.991 wanowski et al,	F	56	-	+	+	0	AcoA	Clipping	Removal	Alive	6	6
994 Scamoni et al,	F	53	-	-	-	CPA	PICA	None	None	Death		
1997	F	50	-	-	-	Petroclival Olfactory	ICA	1th	2th	NA		
	F	67	-	-	-	groove	PcoA	1th	2th	NA		
Ziyal et al, 1998	F	48	-	-	-	Mult. NA	Mult. NA	None	None	NA		

**Table 1.** Details of the Included 77 Patients of Meningioma Coexisting with Intracranial

 Aneurysms

Dolenc et al,													
1998 Tanaiani at al	М	50	-	+	+	Sellar Fronto-	AcoA	None	Removal Embolization	Alive	84	1	
Tancioni et al, 1998 Ogino et al,	F	48	-	+	+		MCA Bi	Clipping L None	Embolization + Removal	Alive	24	12	
1999	F	70	+	-	+	Sellar	AcoA	Clipping 1th	Removal	Alive	1		
Lama et al, 2000	F	69	-	+	+	Pterional	Mmening A	endovascul ar	2th Removal	Alive			
Tachikawa et al, 2002	М	51	-	+	+	Olfactory groove	AethmoA	None 1th	Removal	Alive			
Javadpour et al, 2004 Fischer et al,	F	61	-	+	+	Suprasellar Olfactory	AcoA	endovascul ar	2th Removal	Alive	12	18	
2008	F	72	-	+	+		AcoA	None	None	Death		12	
	F	83	+	-	-	Tentorial	ICA	Coiling		Alive		12	
	F	55	+	-	+	Fronto- basal	AcoA	Clipping		Alive		12	
	М	44	-	+	+	Sphenoid wing	ICA	Coiling + clipping	Removal	Alive		24	
	F	41	-	+	+	Frontal Sphenoid	AcoA	Clipping	Removal	Alive		12	
	F	77	-	+	+	<u>.</u>	ICA Bi	None	Removal	Alive		12	
	М	44	+	-	+	Cerebellar	ACoA	Clipping	Removal	Alive		12	
	F	54	+	-	-	Tentorial	MCA	Clipping	Removal	Alive		12	
	F	59	-	+	+	CPA	ICA Bi		Removal	Alive		12	
	F	61	-	+	+	Olfactory groove Mult.	ACoA	Endovascul ar	Removal	Alive		12	
	Б	66				Frontal,	ICA	Balloon occlusion		Alive		12	
Javalkar et al,	F	66	+	-	-	Parietal	ICA	occlusion		Allve		12	
2009	F	70	-	+	+	Pterional	PCoA Bi	Clipping	Removal	Alive		0,5	
	F	37			-	Petroclival Planum	ICA	Clipping	Removal	Alive		36	
	F	63	+	-	+		ACoA	Clipping 1th Endovascul ar 2th	Removal	NA			
Petrecca et al,	F	61	+	-	+	Clinoidal Sphenoid	PCoA	Clipping	Removal	NA			
2009	F	81	-	+	+	wing	ICA	Clipping	Removal 1th	Alive		0,2	
Maekawa et al, 2009 Suslu et al,	F	72	-	+	+	Convexity	Mmening A	Endovascul ar	Embolization 2th Removal	Alive	1		
2011 Alnaami et al,	F	41	-	+	-	Frontal	ICA	None Endovascul	Removal	Alive		24	
2013	М	34	+	-	+	Falx	PericalA	ar	Removal	Alive	1	0,1	
Kanamori et al, 2013 Zhong et al,	F	64	+	+	+	Petrous	PCoA	Clipping Embolizati	Removal	Alive			
2013	F	56	+	-	+	Parietal	ICA	on 1th	NA	Alive		36	
	F	52	-	+	+	Petroclival	PCoA	Clipping 2th	2th Removal	Alive		36	
	F	41	-	+	+	Parietal Sphenoid	PCoA	Clipping Embolizati	1th Removal	Alive		36	
	F	46	+	-	+	wing Falx,	ICA ACA,	on	None	Alive		36	
	М	49	+	-	+	Planum	ACoA	Clipping 1th	Removal	Alive		36	
	F	50			-	Parietal Sphenoid	MCA	Clipping	2th Removal	Alive		36	
	М	59	-	+	+	<b>.</b>	PCoA	Clipping	Removal	Alive		36	
XX7 · 1	F	44	-	+	+	Temporal	PCoA	Clipping	Removal	Alive		36	
Waqas et al, 2015	F	60	+	-	+	Clinoidal	ICA	Clipping	Removal	Alive		3	

Von Spreckelsen et									Descompressi			
al, 2016 Takeda et al,	М	57	+	+	+	Parasellar Parietal	ICA	None	on	Alive	4	
2017	F	58	-	-	+	convexity	PCoA	None	Removal	Alive		68
	F	75	-	+	+	Parasellar	Pcoa	Removal	Removal	Alive		
	F	63	-	+		Parasagittal	Bi MCA	None 1th endovascul	Removal	Alive		100
	F	58	-	+	+	Clinoidal	ICA	ar	2th Removal Partial	Alive		
	М	84	-	+	+	Parasagittal	PICA	None	Removal	Alive		53
	F	52	-	+	+	Falx	ICA-Ach ICA-	Clipping	Removal	Alive		
Eulate- Beramendi et al,	F	63	-	+	+	Tentorial	PCoA	None 1th endovascul	Removal	Alive		126
2017	F	71	-	+	-	Tentorial	PCoA	ar	2 th Removal	Alive		

A, Aneurysm; T, Tumor; Symp, Symptoms; Ipsi, Ipsilateral; ACA, Anterior Cerebral Artery; AcoA, Anterior Communicating Artery; AchorA, Anterior Choroidal Artery; MCA, Middle Cerebral Artery; ICA, Internal Carotid Artery; PICA, Posterior Inferior Cerebellar Artery; PcoA, Posterior Communicating Artery; BA, Basilar Artery; Ach, Choroidal Artery; PICA, Posterior Inferior Cerebellar Artery; PericalA, Pericallosal Artery; MmeningA, Middle Meningea Artery; AethmoA, Ethmoidal Artery; Mult, multiple; NA, not available; [], Not informed by the author; <u>F, Female; M, Male</u>

#### \*, Time in months

Patient data extracted from previous reviews where the original article could not be found are referenced to the review article which was originally cited.

Covariates	P value	HR	95% CI
Rupted Aneurysms (Yes/No)	0.049	0.099	0.010 - 0.986
Tumor Treatment (Yes/No)	0.01	42.096	4.270 - 415.056
Aneurysm Treatment (Yes/No)	0.065	7.881	0.876 - 70.880

HR, hazard ratio; CI, confidence interval