



Foramen magnum meningiomas: a systematic review and meta-analysis

Luca Paun¹ · Renato Gondar¹ · Paola Borrelli² · Torstein R. Meling^{1,3} 

Received: 30 September 2020 / Revised: 30 December 2020 / Accepted: 11 January 2021
© The Author(s) 2021

Abstract

Foramen magnum meningiomas (FMMs) account for 1.8–3.2% of all meningiomas. With this systematic review and meta-analysis, our goal is to detail epidemiology, clinical features, surgical aspects, and outcomes of this rare pathology. Using PRISMA 2015 guidelines, we reviewed case series, mixed series, or retrospective observational cohorts with description of surgical technique, patient and lesion characteristics, and pre- and postoperative clinical status. A meta-analysis was performed to search for correlations between meningioma characteristics and rate of gross total resection (GTR). We considered 33 retrospective studies or case series, including 1053 patients, mostly females (53.8%), with a mean age of 52 years. The mean follow-up was of 51 months (range 0–258 months). 65.6% of meningiomas were anterior, and the mean diameter was of 29 mm, treated with different surgical approaches. Postoperatively, 17.2% suffered complications (both surgery- and non-surgery-related) and 2.5% had a recurrence. The Karnofsky performance score improved in average after surgical treatment (75 vs. 81, $p < 0.001$). Our meta-analysis shows significant rates of GTR in cohorts with a majority of posterior and laterally located FMM ($p = 0.025$) and with a mean tumor less than 25 mm ($p < 0.05$). FMM is a rare and challenging pathology whose treatment should be multidisciplinary, focusing on quality of life. Surgery still remains the gold standard and aim at maximal resection with neurological function preservation. Adjuvant therapies are needed in case of subtotal removal, non-grade I lesions, or recurrence. Specific risk factors for recurrence, other than Simpson grading, need further research.

Keywords Surgery · Systematic review · Meta-analysis · Meningioma · Foramen magnum · Classification · Outcome

Introduction

Intracranial meningiomas account for 25 to 40% of all primary tumors of the central nervous system [30, 38, 43]. About 30% are diagnosed incidentally, while the remaining part is frequently detected when a compression of adjacent neural structures becomes symptomatic [34]. Whereas microsurgical resection is the gold standard for the treatment of meningiomas [32, 50–52], radiotherapy (RT) or stereotactic radiosurgery (SRS) may be considered for patients who are not surgical

candidates, for deep tumors, or for atypical meningiomas either after subtotal resection or after recurrence [39, 40].

Foramen magnum meningiomas (FMMs) are skull base meningiomas that account for 1.8 to 3.2% of all meningiomas [1, 5, 15, 47, 49, 51]. They arise from the arachnoid layer at the craniocervical junction, a region defined anteriorly between the lower third of the clivus and the upper margin of C2 body, laterally from the jugular tubercle to the upper margin of C2 lamina and posteriorly from the anterior edge of the squamous occipital bone to the spinous process of C2. The insertion on the dura allowed Bruneau and George [17, 26] to classify FMM as anterior if insertion is on both sides of the anterior midline, lateral if insertion is between the midline and the dentate ligament, or posterior.

FMMs are prone to develop multiple neurological deficits, both pre- and postoperatively [23, 53, 59, 65, 76, 82], due to the neighboring skull base neural and vascular structures, like the V3 and V4 segments of the vertebral artery, the cranial nerves IX–XII, the posterior inferior cerebellar artery (PICA), and the brainstem. These anatomical relationships can be

✉ Torstein R. Meling
torsteinmeling@gmail.com

¹ Department of Neurosurgery, Geneva University Hospitals, Rue Gabrielle-Perret-Gentil 4, 1205 Geneva, Switzerland

² Department of Medical, Oral and Biotechnological Sciences, Laboratory of Biostatistics, University “G. d’Annunzio” Chieti-Pescara, Chieti, Italy

³ Faculty of Medicine, University of Geneva, Geneva, Switzerland

challenging to approach, as the majority (> 80%) of FMMs arise from the anterior or anterolateral aspect of the foramen magnum, i.e., anterior to the dentate ligament [18, 27, 28].

Aside the location and anatomical boundaries, decision making, and management are also influenced by their histological grading, chronologic behavior, and patients' age, health status, and comorbidities [30]. In some cases, a stabilization may be needed when the lesion or the resection itself causes a mechanical instability. For symptomatic FMMs or tumors with documented growth, the primary treatment is surgical resection [45, 50]. The most feasible approaches remain posterior or postero-lateral to the foramen magnum [8, 17, 25], as anterior approaches have a higher risk of meningitis, neurological morbidity, or mechanical instability [16, 29, 41, 61, 65, 76]. On the other hand, posterior or postero-lateral approaches also carry risks to the brainstem, cranial nerves, and vessels.

With this systematic review and multivariate analysis, our goal is to detail the epidemiology, clinical features, surgical aspects, and clinical outcomes after surgery for FMMs. Once the state of affairs is better described, we will proceed to a description of a multicenter prospective cohort, focusing on potential knowledge gaps identified.

Methods

Search strategy, inclusion criteria, and study selection

This study protocol followed the Preferred Reporting Items for Systematic reviews and Meta-Analyses (PRISMA-P) 2015 guidelines [70]. No registration was needed. We conducted a restricted search using the keywords (Meningioma AND Foramen Magnum) OR (Meningioma AND Craniovertebral Junction) on April 06, 2020 of the following databases: Embase, Cochrane Library, PubMed, and Google Scholar. This resulted in a list of 360 references. In addition, 15 other potentially relevant studies were marked after analysis of the selected references. The first two authors (LP and RG) independently screened all titles and abstracts, and full-text copies of all relevant articles were obtained. In case of a discrepancy, the senior author (TRM) arbitrates until a consensus among the authors was reached (Fig. 1).

The following inclusion criteria were used: (1) Case series, mixed series, or retrospective observational cohorts on FMMs with description of the surgical technique; (2) samples of at least 10 meningioma patients; (3) studies written in the English and French; (4) studies published since 1990, as the standards of micro-neurosurgery has significantly improved since then and results before this era are not comparable [52].

In total, 375 abstracts were screened, and 50 papers were retained for full manuscript screening. Fourteen articles did not present enough data to meet the inclusion criteria (case

series or retrospective cohorts with less than 10 meningioma); one article was written in Spanish, another was a review, and lastly, the article from Bertalanffy et al. [10] included cases operated during the 1980s and presented insufficient data on demographics or outcomes.

Risk of bias and quality of studies

The accepted articles were independently graded by one author (LP) according to the Newcastle–Ottawa Quality Assessment Scale for quality assessment of non-randomized studies [80]. The level of evidence for each study was evaluated using the Oxford Centre for Evidence Based Medicine guidelines [58].

Data collection

The two first authors (LP and RG) extracted the data independently. Data extracted included the following items: (1) study ID; (2) study characteristics (author, year, country, type of study); (3) patient demographics; (4) sample size; (5) mean maximal lesion dimension; (6) preoperative and postoperative Karnofsky Performance Status (KPS); (7) lesion location (anterior, lateral, or posterior); (8) preoperative surgery and/or RT; (9) World Health Organization (WHO) meningioma grade; (10) recurrence; (11) surgical technique (including surgical approach, vertebral artery (VA) transposition, jugular tuberculum resection, mastoidectomy, number and extent of occipital condyle (OC) resection, cervical instability, and eventual need for fixation [48]); (12) neurological outcome (improved, unchanged or worsened); (13) Simpson [74] resection grade (gross total removal (GTR) if Simpson grades I and II, and subtotal resection (STR) if Simpson grades III and IV); (14) postoperative complications; (15) postoperative morbidity (transient or permanent); (16) postoperative mortality; (17) postoperative follow-up (FU) time; (18) postoperative RT or stereotactic radiosurgery (SRS); and (19) overall survival (OS).

Statistical analysis

Results for continuous variables are reported as mean \pm standard deviation (SD) or range. For articles that did not report mean and SD, we estimated the mean and SD according to the methodology described by Hozo et al. [33]. Categorical variables are presented as median and quartiles or by absolute and relative frequencies.

A meta-analysis was performed, firstly by excluding selection bias through an Egger's test for small-study effects. Subsequently, a random effects-model was used to search for a correlation between meningioma characteristics (surgeon/center, location, and size) and GTR rate.

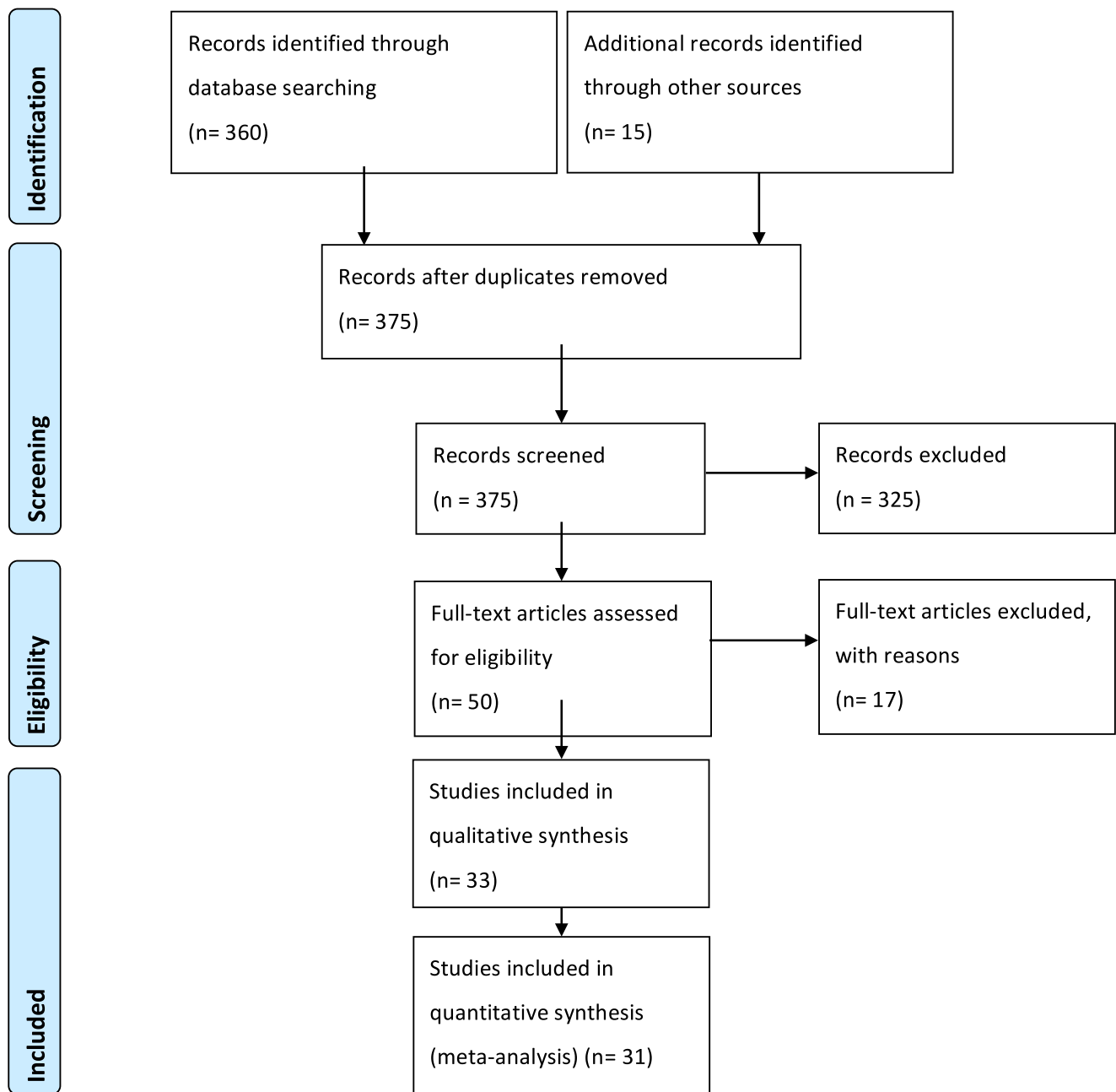

Fig. 1 PRISMA-P flow-chart and search strategy

Results

Patient demographic results

From 1996 to 2020, we considered 33 retrospective or case series studies (Table 1). No prospective cohorts were found. One thousand fifty-three patients were included, with a mean study sample size of 33 patients (Table 1). As expected from meningioma epidemiology, females were found to be more affected ($N = 567$; 53.8%) than males ($N = 272$; 25.8%). For 214 patients, the gender was not stated. The mean age was of 52.4 years with a range of 10 to 81 years (Table 1). Forty-four

patients already benefited from a precedent FM surgery and 31 had RT before surgical resection (Table 1).

Meningioma characteristics

Most of the 1053 surgically treated meningiomas were located in the anterior part of the foramen magnum (65.6%). In two studies, the exact location was not detailed. The mean maximal diameter was 29.1 mm (range 3–89.5) with most of the lesions benign, i.e., WHO grade I. Information regarding WHO grade was lacking for 724 (68.8%) meningiomas (Tables 2 and 3).

Table 1 Summary of all included studies on FMM with follow-up data

Study design	Retrospective Case series
Number of patients	Total: 1053 Mean: 33
Age (years)	Mean: 52.4 years Range: 10–81
Gender	Not stated: 214 Female: 567 Male: 272
Localization (%)	Anterior: 65.6 Lateral: 21.6 Posterior: 12.8
Maximal diameter (mm)	Mean: 29 Range: 3–89.5
KPS preoperative	Mean: 75
WHO grade (<i>N</i>)	Grade I 318, grade II 10, grade III 1, NA 724
Preoperative surgery (<i>N</i>)	44
Preoperative radiotherapy (<i>N</i>)	31
Recurrence (%)	2.5
Mean resection (%)	GTR (Simpson I and II): 80 STR (Simpson III and IV): 20
Postoperative complication (%)	17.2
Follow-up (months)	Mean 51 Range 0–258
KPS postoperative	Mean: 81 Range: 0–100
Postoperative radiotherapy (<i>N</i>)	43

Aside from meningiomas themselves, other anatomical relationships and mechanical consequences were in some cases meticulously described. Vertebral artery encasement was mentioned in 8 of 33 studies and was found in at least 178 patients (40.0%) (Table 2). A mechanical instability is a possible complication from tumoral bone invasion or from partial or complete occipital condyle resection [44], but it was not possible to quantify the rate due to imprecise data reporting (Table 2).

Surgical approaches and anatomical challenges

A large variety of surgical approaches were used both inter- and intra-institutionally (Table 3). The approaches were cited, but no quantitative data was given in most of the studies. Among the preferred ones were the far lateral (FL) [24, 37, 68, 71, 78], modified far lateral (modified FL) [56, 75], Extended far lateral (EFL) [37], extreme lateral (EL) [3, 6, 37, 42, 60, 66, 73, 78], lateral (Lat) [14, 46], suboccipital (SO) [9, 11, 13, 19, 21–23, 29, 35, 78, 79], transcondylar (TC) [2, 7,

36, 62, 64], transoral (TO) [4, 20, 63], or transpetrosal [54] with small technical variations also described (Table 3).

The occurrence or extent of condyle resection was frequently not stated, but in four cohorts (12.1%), some degree of condyle resection was performed in all patients; in seven cohorts (21.2%), condyle resection was performed in at least half of patients, and in 11 cohorts (33.3%), less than one-third of the condyle was resected, whereas in 4 cohorts (12.1%), a maximum of two-thirds of condyle mass was resected unilaterally (Table 3). To our knowledge, no cranio-cervical fixation was performed.

Outcomes and recurrence

The mean follow-up was of 51 months, with a range of 0–258 months (Tables 1 and 2). 2.5% had a recurrence. Forty-three (4.1%) patients had postoperative RT. The mean preoperative KPS was of 75, with a slight improvement into a mean of 81 ($p < 0.001$) after surgical treatment. Mortality rates ranged from 0 to 16.6% (Table 3). Morbidity was classified as

Table 2 Overall patient demographics, meningioma characteristics, and preoperative status

Year, author	Sample size (n)	Gender (n, M/F)	Mean age (years \pm SD, range)	Location (%)			KPS (mean \pm SD)		Mean maximal diameter (mm \pm SD, range)	VA encasement (%)	Instability
				Ant	Lat	Post	Preop	Postop			
1996, Samii [67]	38	25/13	49	95	5	66	64	NA	40	0	
1997, George [26]	40	11/29	51.6 (14–76)	45	52.5	2.5	NA	13 (3–25)	38	NA	
1999, Shamma [71]	10	NA	41 (14–75)	50	50	NA	NA	NA	NA	Yes	
1999, Salas [66]	24	NA	NA	100	74.7 \pm 4.69	70	76.4 \pm 4.33	35 (10–56)	NA	0	
2000, Amautovic [5]	18	5/13	58 (36–77)	100	80.2 (40–100)	85.5	65 (40–80)	NA	NA	0	
2001, Roberti [65]	21	14/28	47 (10–81)	100	NA	NA	NA	31 (5.3–89.5)	NA	NA	
2001, Goel [29]	17	6/11	39.2 (17–72)	100	64	8	NA	31.4 (21–38)	59	0	
2002, Bertalanffy [9]	25	NA	NA	64	28	8	NA	NA	NA	NA	
2003, Boulton [15]	10	2/8	55 (34–72)	60	10	30	NA	NA	NA	NA	
2004, Wang [79]	11	4/7	49 (16–69)	100	NA	NA	NA	(21–40)	NA	NA	
2004, Pannir [59]	22	4/18	47 (18–74)	91	9	73	94	NA	40	0	
2005, Margalit [46]	18 (42)	14/28	47 (14–80)	100	NA	NA	NA	34 (21–59)	NA	NA	
2006, Bassioui [8]	25	6/19	59.2 (33–78)	32	57	11	89 (30–100)	29 (18–43)	43	NA	
2006, Shin [72]	16	NA (16/30)	41.1 (8–76)	NA	NA	NA	NA	NA	NA	0	
2009, Wu [82]	114	46/68	52.3 (28–76)	70.2	21.1	8.8	72.5 \pm 8.3	33.5 (15–47)	40.4	NA	
2009, Kandenwein [35]	16	4/12	61 (40–85)	81.3	12.5	6.3	NA	(20–60)	NA	0	
2009, Borba [14]	15	1/14	55.9 (42–74)	53.3	46.7	NA	NA	27 (20–50)	NA	NA	
2010, Kano [36]	23	8/15	56 (26–70)	39.1	60.9	NA	NA	25.9 (12–50)	NA	0	
2010, Cusimano [21]	20	NA	NA	55	25	20	NA	NA	50	0	
2010, Bruneau [18]	107	NA	NA	39.4	54.8	5.8	NA	NA	NA	NA	
2012, Talaecchi [76]	64	16/48	59 (27–82)	37.5	62.5	> 70 (34), 60–70 (11) e < 60 (19)	NA	35	48	NA	
2013, Lynch [44]	12	3/9	48.3 (33–61)	91.6	8.4	NA	NA	35.1 (21–48)	Y	NA	
2014, Colli [19]	13	2/11	54.15 \pm 15.4 (28–77)	38.5	53.8	7.7	> 80 (9)	25.6	Y	NA	
2015, Moscovici [56]	33	NA (12/32)	NA 52 (14–77)	100	NA	NA	NA	NA	NA	NA	
2016, Tao [77]	26	NA (19/30)	48.6 \pm 13.3	38.8	61.2	NA	NA	30 (10–64)	NA	NA	
2016, Park [60]	16	NA (6/22)	NA (48.9) (22–69)	100	NA	NA	NA	30 (17–43)	Y	NA	

Table 2 (continued)

Year, author	Sample size (n)	Gender (n, M/F)	Mean age (years \pm SD, range)	Location (%)		KPS (mean \pm SD)		Postop	Mean maximal diameter (mm \pm SD, range)	VA encasement (%)	Instability
				Ant	Lat	Post	Preop				
2016, Yamahata [83]	16	3/13	58.4 \pm 11 (38–77)	NA	NA	NA	(77 (60–100)) 76.25	(78 (0–100)) 93.75	28 \pm 7.5 (17–48)	Y	0
2016, Dobrowolski [23]	24	6/18	52 (10–82) 49.4	12.5	16.7	70.8	85 (70–100)	NA	25.08	Y	NA
2017, Li et al. [41]	185	61/124	49.4 \pm 11.5	65.9	26.5	7.6	80	80	33 \pm 7	Y	NA
2017, Bocchetti [13]	14	4/10	64.5 (55–77)	42.9		57.2	NA	NA	16.07	No	NA
2019, Bilgin [12]	11	3/8	60.8 (32–75)	36.3	18.2	45.5	72.72	84.54	NA	NA	NA
2019, Giordano [28]	39	16/23	53 \pm 14 (15–78)	84.6		15.4	NA	NA	31.1 \pm 10.7	Y	NA
2019, Magill [45]	28	8/20	57.2 (30.6–74.4)	54	28	18	NA	NA	30 (12–47)	Y	NA

M, male; F, female; SD, standard deviation; KPS, Karnofsky performance status; VA, vertebral artery

transient or permanent depending on its presence at the end of clinical follow-up (Table 3).

Postoperatively, 17.2% (range 0–91) of the patients suffered complications (both surgery-related and non-surgery-related). Surgical outcomes were trichotomized into clinical improvement, stability, or deterioration. This compromise was made because of the vast heterogeneity of different outcome scales used in the considered studies. Among the most commonly used scales, we find Glasgow Outcome Scale (GOS) and modified Rankin Score (mRS) (Table 3). Only 16 studies reported outcomes, and most of these ($N = 11$) had more cases with postoperative clinical improvement than worsening (Table 3).

A quantitative analysis was conducted to assess a potential correlation between GTR (Simpson I and II) and tumor location (anterior or non-anterior) or GTR and tumor maximal diameter (Figs. 2, 3, 4, and 5). The first meta-analysis was conducted on 31 studies and showed an important heterogeneity (Fig. 2). We used a random-effects model and divided the study population in two subgroups: $\leq 50\%$ or $> 50\%$ meningiomas located anteriorly (Fig. 3). Egger's test for small-study effects ensured no publication bias ($p = 0.566$). Heterogeneity was higher in studies presenting $> 50\%$ anterior FMM ($p = 0.025$). The respective forest plot showed a significant higher rate of GTR ($p = 0.025$) for those cohorts with predominant lateral or posteriorly located FMM ($\leq 50\%$ in anterior location), if analyzed separately (Fig. 4). This observation can be explained by an easier access to the tumor when located lateral or posterior to neurovascular components of the FM. The second quantitative analysis included 20 studies and was also limited by a high heterogeneity. Here, the focus was to correlate GTR and the ratio tumor diameter:FM dimension (Figs. 4 and 5). We used a random-effects model and divided the considered population in three subgroups, according to mean meningioma maximal diameter. We divided the studies in group 1 (FMM size between 0 and 25 mm included), group 2 (> 25 and ≤ 30 mm) and group 3 (> 30 mm). Egger's test confirmed no publication bias ($p = 0.537$). The forest plot showed a significant higher rate of GTR in group 1, i.e. for FMMs smaller than 25 mm ($p < 0.05$).

Discussion

Our systematic review confirms that foramen magnum meningioma (FMM) is a rare pathology that requires high microsurgical expertise. Clinical series from major centers range from a few cases (5–6) to a maximum of 185, with only three centers having more than 100 cases reported (Table 1). One effect of this limited FMM case load is the difficulty to systematize approaches, strategies, and outcome measurements. This limitation ultimately prevents proper comparison between cohorts and centers and their surgical results in a long-term

Table 3 Surgical approaches and strategies, meningioma histology, and outcomes

Year, Author	WHO grade	Surgical approach	CR (%)	Extent CR	Outcome* (%)	Resection (%)			Morbidity rate (%)	Mortality rate (%)	Recurrence (% during FU)	Postop RT (N)	Follow-up (months)
						GTR	STR	Permanent					
					↑	=	↓						
					I	II	III						
1996, Samii [67]		PM, LSO	17.5	1/3	90	2.5	7.5	63	30	37	5	6	21
1997, George [26]		PLA, ALA, MPA	100	Partial	70	0	30	87.5	10	NA	0	7.5	57.6
1999, Sharma [71]		PM, FL	0.0	0	NA	NA	NA	100	NA	NA	NA	15	NA
1999, Salas [66]		TC/ELTJ	100	1/3	NA	NA	NA	66	33	NA	0	0	14.8
2000, Arnaoutic [5]	18	0	100	1/2-1/3	89	11	0	75	12.5	55	11.1	16.6	40
2001, Roberti [65]		EL TC	NA	2/3-2/4	NA	NA	NA	76	24	NA	21.5	9.5	19.3
2001, Goel [29]		SO	11.8	1/3-1/4	100			82	18	60	6	NA	43
2002, Bertalanffy [9]		SO	NA	NA	NA	NA	NA	NA	NA	NA	NA	NA	NA
2003, Boulton [15]		SO	0	0	70	20	10	90	10	40	10	0	33
2004, Wang [79]		NA	NA	NA	6	NA	2	64	36	NA	NA	0	NA
2004, Pamin [59]	21	1	0	SO, FL	NA	NA	NA	95.5	4.5	27	4.5	0	40
2005, Margalit [46]		Lat	50.0	Partial	NA	NA	NA	61.1	38.8	NA	NA	5.5	NA
2006, Bassoumi [8]	23	2	0	FL	88	NA	NA	96	4	40	8	4	73.2
2006, Shin [72]		EL	43.7	1/3	NA	NA	NA	NA	NA	NA	NA	NA	66.1
2009, Wu [82]		PM, FL, EFL	0.9	1/3-1/2	NA	NA	NA	86	14	NA	NA	1.8	90.3
2009, Kandenwein [35]		SO	18.7	1/3	50	31.2	12.5	87.5	12.5	18.75	43.75	6.3	43.5
2009, Borba [14]		Lat	53.3	1/32/3	NA	NA	NA	80	13.3	6.7	6.7	0	23.6
2010, Kano [36]		SO, TC, Transpetr	NA	NA	NA	NA	NA	65.2	34.7	30.4	17.4	0	42.8
2010, Cusimano [21]		EL, PM, SO	0	0	75	10	15	75	25	40	10	0	33.1
2010, Bruneau [18]		FL, AL, SO	NA	NA	NA	NA	2.8	86	11	NA	NA	1.8	NA
2012, Talacchi [76]		SO	NA	NA	27	16	54	81	19	91	9	0	138
2013, Lynch [44]	12	0	0	SO	NA	NA	41.6	83.3	16.6	NA	NA	16.6	98.4
2014, Colli [19]	13	0	0	FL	7.6	53.84	30.76	69.2	30.8	38.5	7.7	7.7	47.31
2015, Moscovici [56]		Modified FL	NA	1/3	NA	NA	NA	48	22	11.4	6.8	0	NA
2016, Tao [77]		SO, FL	NA	NA	NA	NA	22.4	85.7	14.3	NA	NA	4.1	40.18
2016, Park [60]		SO	100	<1/3	28.6	93.8	6.3	NA	14.2	0	0	0	50.4
2016, Yamahata [83]		FL, TC	25	NA	25	93.8	6.3	NA	25	NA	NA	NA	NA
2016, Dobrowolski [23]	NA	NA	8.3	1/3	NA	NA	NA	80	20	NA	8	NA	45.6
2017, Li et al. [41]	180	5	0	SO, EFL, FL RC, FLTC	Y	NA	62.7	37.3	83.2	16.8	28.6	14.1	110.3
2017, Bocchetti [13]	14	0	0	SO	NA	NA	NA	100	14.28	NA	NA	0	24
2019, Bilgin [12]	11	0	0	SO, FL	36	1/3	NA	82	18	18.8	NA	0	18
2019, Giordano [28]		SO, FL	NA	NA	NA	NA	NA	74.4	25.6	NA	NA	0	NA
2019, Magill [45]	26	2	0	SO, FL	63	NA	NA	39	61	NA	NA	0	70.8

*each study used different scales to measure outcome (GOS, modified Rankin Score, among others)

WHO, World Health Organization; CR, condyle resection; GTR, gross total resection; STR, subtotal resection; FU, follow-up; RT, radiotherapy; PM, paramedian; LSO, lateral suboccipital; PLA, posterolateral approach; ALA, anterolateral approach; MPA, midline posterior approach; FL, far-lateral; TC, transcondylar; ELTJ, extreme-lateral transjugular; TC, transcondylar; SO, suboccipital; Lat, lateral; EFL, extended far-lateral; Transpetr, transpetrosal; MSO, midline suboccipital; RC, retrocondylar

Fig. 2 Quantitative analysis with a forest plot representation of GTR according to FMM location ($\leq 50\%$ or $> 50\%$ of meningiomas located anteriorly). GTR, gross total resection; FMM, foramen magnum meningioma



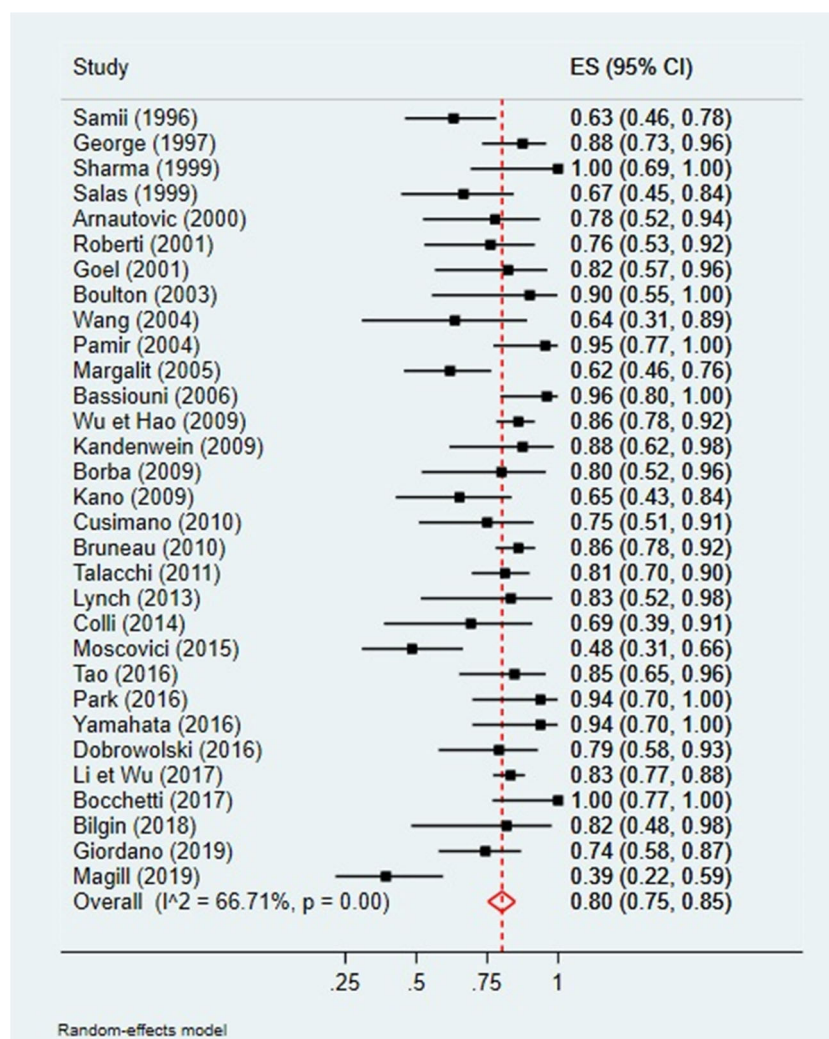

fashion. Lack of WHO grading, not mentioned in more than half of cases, did not permit a histological analysis nor correlation.

Arising from an intricate anatomical area close to vital functions, FMMs are undoubtedly complex to treat and even the most experienced skull base teams report a relatively high overall mean complication rate of 17.2% (Table 1). However, despite the morbidity inherent to FMM surgery, our analysis shows a significant KPS improvement after surgery of 7 points ($p < 0.001$), which is likely to be an underestimation as the mean follow-up time was short in most of the clinical series. Further observations from this qualitative and quantitative review include (1) - most meningiomas arise from the anterior or lateral wall of the FM; (2) - the available data regarding bony meningioma invasion or condyle resection and long-term clinical (pain) or radiological (C0-C2 translation or dislocation) craniocervical junction instability is scarce [12, 72]; (3) - the follow-up for FMM is too short to allow conclusions about long-term progression-free survival or recurrence (less than 5 years); (4) - on average, patients

improve KPS after surgery ($p < 0.001$); (5) - FMM size < 25 mm and non-anteriorly tumor location significantly increases the rate of GTR.

By excluding series prior to 1990, we ensured that only the microneurosurgical era was considered, but there has also been an important trend of lower mortality and morbidity rates of meningioma surgery over the past three decades [52]. Important technological advancements include the optical performance of microscopes, advanced real-time angiography, tumor imaging and augmented reality, as well as angled endoscopes that can help to visualize hidden angles. Also, neuronavigation probably flattened the learning curve with respect to anatomical recognition during surgery. Lastly, neuromonitoring with evoked potentials and cranial nerves mono- or bipolar stimulation and intraoperative function assessment have allowed for safer resections. Mortality rates higher than 10% were mainly observed in the smaller series (Tables 2 and 3), but the mortality rates are still higher than those for meningiomas in other locations [50].

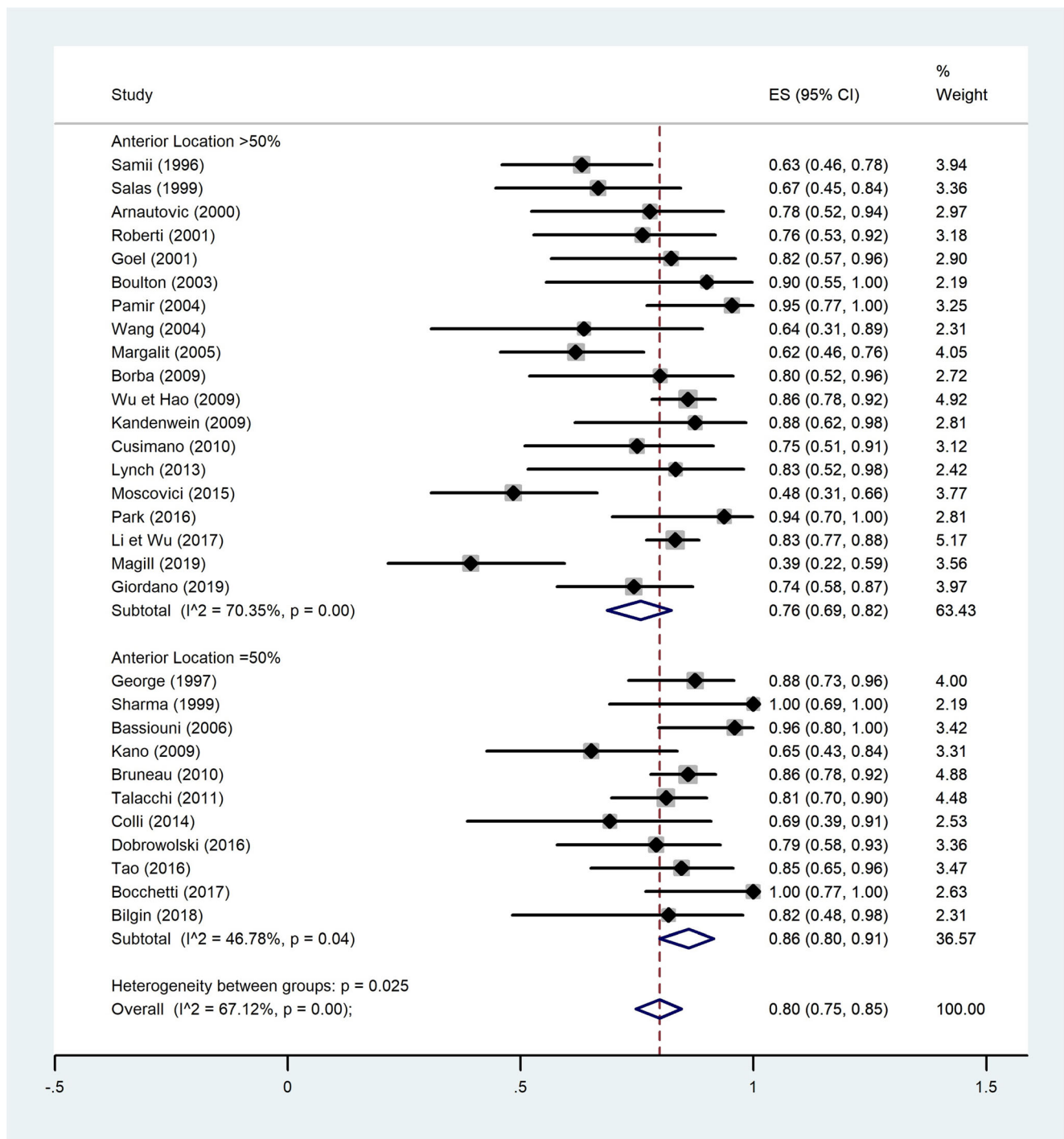

Fig. 3 Quantitative analysis with a forest plot representation demonstrating a significant GTR rate for studies with predominantly non-anterior FMM. GTR, gross total resection; FMM, foramen magnum meningioma

Morbidity remains difficult to separate from complication rate and furthermore lacks distinction between transient and permanent in most series. Tumor-dependent risk factors of increased morbidity include anterior tumor location [27, 67], tumor invasiveness and extradural extension [18], recurrent lesions with adhesions [67], VA encasement [31], absence of arachnoidal sheath [8], and tumor size. The most common

preoperative deficits are lower cranial nerves palsies, which tend to recover almost completely after surgery [67], but Samii et al. [67] found lower recovery potentials after *en plaque* meningiomas or recurrent tumors.

With regard to extent of resection, our meta-analysis correlates GTR with FMM size (< 25 mm) and non-anterior location when subdividing and selecting cohorts according to

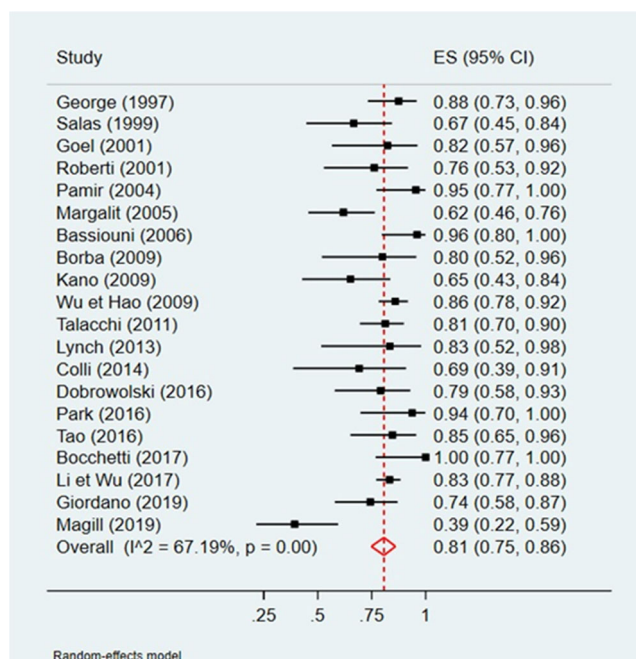

Fig. 4 Meta-analysis of GTR by tumor-to-foramen magnum ratio with a forest plot representation. The analysis used FMM mean maximal diameter. We divided the studies in group 1 (ratio between 0 and 25% included), group 2 (ratio 25–30% included), and group 3 (ratio superior to 30%). GTR, gross total resection; FMM, foramen magnum meningioma

these parameters (Figs. 3 and 5). The question remains whether the average 80.9% of GTR (Simpson I and II) is as reliable in such anatomically rich region as it is in less eloquent and free areas, for instance convexity location [32]. Among the factors preventing GTR, the literature identifies vertebral artery (VA) encasement [67] and extradural extension [27] as independent vectors. For now, no further independent risk factors for subtotal resection of FMM were identified. However, it would be easy to imagine that the preferred surgical approach could be one of these limiting factors if randomization was allowed for such variable. Instead, surgeons' experience and trust guide this choice.

The most commonly used approaches in the existing literature comprise the far-lateral approach [57, 64, 81], and the extreme-lateral approach [37, 69], also named antero-lateral approach. The former is a lateral suboccipital approach just medial to the occipital condyle and C1 upper facet joint, while the latter is a direct lateral way, anterior to the sternocleidomastoid muscle and between the internal jugular vein and the VA. Both approaches permit drilling of the occipital condyle but result in different angles of approach. The far-lateral approach was the preferred choice of most groups, even for anterior FMMs (Table 3). During this approach, the VA is controlled in the horizontal portion of the V3 segment, above the C1 posterior arch. It can be further divided in retro-transcondylar, but usually needs less condyle destruction to

provide a good exposure. The extreme-lateral approach usually goes partially transcondylar and implies VA transposition and one-third to half occipital condyle and upper C1 facet-joint drilling without any secondary instability described [5]. All in all, the increased surgical corridor and exposure do not seem to be enough to compensate for the risks of accessory nerve dissection, VA dissection or rupture, and instability related with more condyle drilling [17, 77, 83]. Other approaches include the transoral path which is linked with increased risk of CSF fistula and meningitis after crossing of the contaminated oral cavity, poor access to laterally extending tumors resulting in a low rate of complete resection, and increased risk of postoperative instability and velopalatine insufficiency [20, 55]. It is of notice that posterior midline approaches, even if they do not allow a full vascular and neurological tissue control in some specific meningiomas, are still preferred by some authors. This can be explained by their feasibility with less potential approach-dependent complications and with shorter operative time.

Vertebral artery (VA) encasement and its management during surgery remains an anatomically and technically interesting aspect. In general, the reported series failed to present details on the topic. One can probably deduct that VA was often spared and left with some residual tumor, but still little is written on recurrence or need for irradiation in such cases. Similarly, there is a lack of information with respect to mechanical instability in FMM, both from bony invasion and iatrogenic condyle resection. This is an increasingly important subject as it can cause secondary compression through luxation of the cervical spine, neural compression, or chronic headache and neck pain with a major impact in patients' quality of life and outcome. Authors tend to agree that condyle resection should be, if possible, limited to the destroyed or invaded bone, and stays overall safe if less than half of the C0-C2 joints are resected [25].

Over the last 30 years, the treatment paradigm for meningiomas has changed. Instead of aiming for complete tumor resection at all cost, tumor reduction surgery within the best secure margins is often preferred nowadays [30, 39]. This paradigm shift follows a tendency also seen for other central nervous system tumors with no harm for progression-free survival. Also, the targeting of stereotactic radiosurgery has become more accurate when compared with old external beam radiation devices, probably opening a window for safer irradiation while protecting the neighboring structures. Lastly, proton-beam therapy is also a potentially interesting technique that remains underreported for FMM.

It is important to centralize FMM treatment in referral centers, permitting neurosurgeons to be exposed to an adequate specific surgical volume. This facilitates an appropriate training, independently from the surgical approach, resulting in a lower rate complication and morbidity and increased extent of safe tumor resection.

Fig. 5 Meta-analysis of GTR by mean maximal meningioma diameter with a forest plot representation. FMM mean diameter was divided into 3 subgroups (group 1 (0–25 mm), group 2 (> 25 and ≤ 30 mm) and group 3 (> 30 mm). GTR, gross total resection; FMM, foramen magnum meningioma



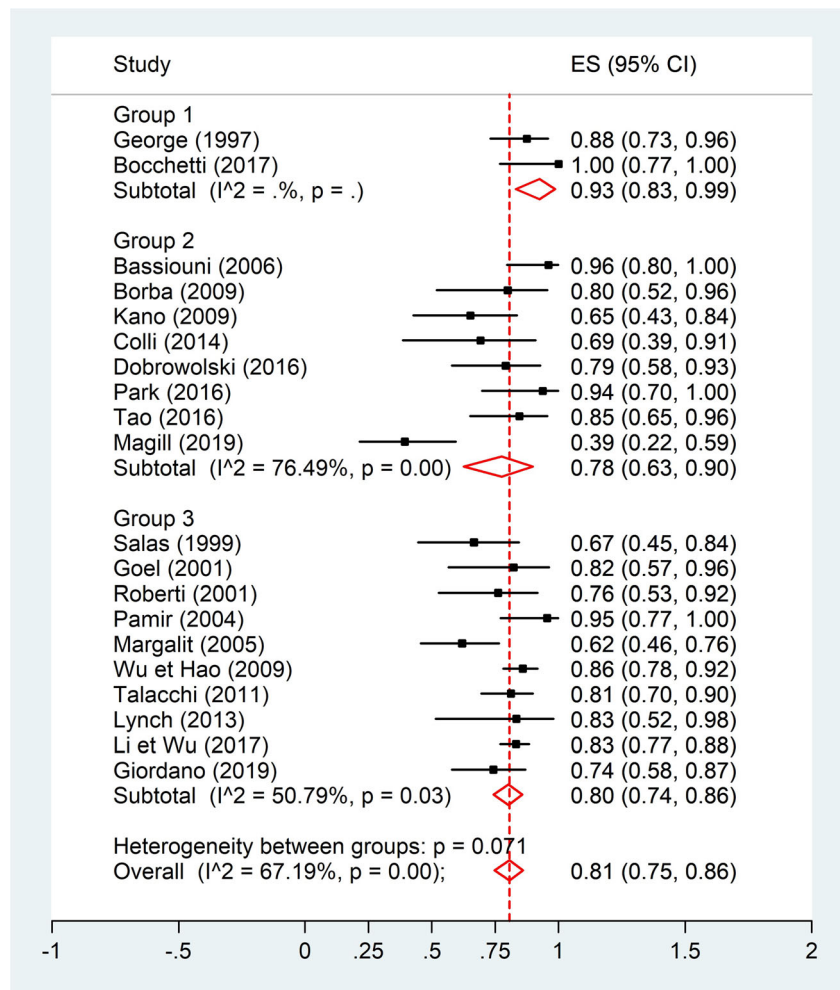

Conclusion

FMM is a challenging and rare pathology that has to be considered from a multidisciplinary point of view. At the moment, surgery remains an essential procedure to obtain tissue and to reduce brainstem compression and edema. If in the past surgery was considered the panacea of this disease, nowadays, surgery should be considered a “primum inter pares” tile in the treatment process, concentrated in highly specialized referral centers, where radiotherapists, geneticists, and oncologists should help to give to the patient the best possible quality of life with the maximal resection and without compromising neurological and vascular function.

Author contribution LP—Project draft, literature review, data extraction/analysis, and manuscript writing

RG—Data extraction/analysis and manuscript writing

PB—Data analysis and manuscript writing

TRM—Project draft, data analysis, manuscript writing, overall project supervision

Funding Open Access funding provided by Université de Genève.

Data availability Not applicable—only review of literature

Declarations

Ethics approval and consent to participate Not applicable—only review of literature. Not applicable as no new patients were involved in this research.

Consent for publication Not applicable—only review of literature

Conflict of interest The authors declare no competing interests.

Code availability Not applicable

Open Access This article is licensed under a Creative Commons Attribution 4.0 International License, which permits use, sharing, adaptation, distribution and reproduction in any medium or format, as long as you give appropriate credit to the original author(s) and the source, provide a link to the Creative Commons licence, and indicate if changes were made. The images or other third party material in this article are included in the article's Creative Commons licence, unless indicated otherwise in a credit line to the material. If material is not included in the article's Creative Commons licence and your intended use is not permitted by statutory regulation or exceeds the permitted use, you will need to obtain

permission directly from the copyright holder. To view a copy of this licence, visit <http://creativecommons.org/licenses/by/4.0/>.

References

- Akalan N, Seckin H, Kilic C, Ozgen T (1994) Benign extramedullary tumors in the foramen magnum region. *Clin Neurol Neurosurg* 96:284–289. [https://doi.org/10.1016/0303-8467\(94\)90115-5](https://doi.org/10.1016/0303-8467(94)90115-5)
- Al-Mefty O, Borba LA, Aoki N, Angtuaco E, Pait TG (1996) The transcondylar approach to extradural nonneoplastic lesions of the craniocervical junction. *J Neurosurg* 84:1–6. <https://doi.org/10.3171/jns.1996.84.1.0001>
- Alshafai NS, Klepinowski T (2019) Extreme lateral approach to the craniocervical junction: an update. *Acta Neurochir Suppl* 125:171–174. https://doi.org/10.1007/978-3-319-62515-7_25
- Amelot A, Terrier LM, Lot G (2018) Craniocervical junction transoral approach: predictive factors of complications. *World Neurosurg* 110:568–574. <https://doi.org/10.1016/j.wneu.2017.09.135>
- Arnautovic KI, Al-Mefty O, Husain M (2000) Ventral foramen magnum meningiomas. *J Neurosurg* 92:71–80. <https://doi.org/10.3171/spi.2000.92.1.0071>
- Babu RP, Sekhar LN, Wright DC (1994) Extreme lateral transcondylar approach: technical improvements and lessons learned. *J Neurosurg* 81:49–59. <https://doi.org/10.3171/jns.1994.81.1.0049>
- Barut N, Kale A, Turan Suslu H, Ozturk A, Bozbuga M, Sahinoglu K (2009) Evaluation of the bony landmarks in transcondylar approach. *Br J Neurosurg* 23:276–281. <https://doi.org/10.1080/02688690902814725>
- Bassiouni H, Ntoukas V, Asgari S, Sandalcioglu EI, Stolke D, Seifert V (2006) Foramen magnum meningiomas: clinical outcome after microsurgical resection via a posterolateral suboccipital retrocondylar approach. *Neurosurgery* 59:1177–1185; discussion 1185–1177. <https://doi.org/10.1227/01.NEU.0000245629.77968.37>
- Bertalanffy H, Benes L, Becker R, Aboul-Enein H, Sure U (2002) Surgery of intradural tumors at the foramen magnum level. *Oper Techn Neurosurg* 5:11–24. <https://doi.org/10.1053/otns.2002.00000>
- Bertalanffy H, Gilsbach JM, Mayfrank L, Klein HM, Kawase T, Seeger W (1996) Microsurgical management of ventral and ventrolateral foramen magnum meningiomas. *Acta Neurochir Suppl* 65:82–85. https://doi.org/10.1007/978-3-7091-9450-8_23
- Bertalanffy H, Seeger W (1991) The dorsolateral, suboccipital, transcondylar approach to the lower clivus and anterior portion of the craniocervical junction. *Neurosurgery* 29:815–821. <https://doi.org/10.1097/00006123-199112000-00002>
- Bilgin E, Çavus G, Açıık V, Arslan A, Olguner SK, Istemen I, Gezercan Y, Ökten AI (2019) Our surgical experience in foramen magnum meningiomas: clinical series of 11 cases. *Pan Afr Med J* 34:5. <https://doi.org/10.11604/pamj.2019.34.5.17536>
- Bocchetti A, Cioffi V, Gragnaniello C, de Falco R (2017) Versatility of sub-occipital approach for foramen magnum meningiomas: a single centre experience. *J Spine Surg* 3:411–418. <https://doi.org/10.21037/jss.2017.09.03>
- Borba LA, de Oliveira JG, Giudicissi-Filho M, Colli BO (2009) Surgical management of foramen magnum meningiomas. *Neurosurg Rev* 32:49–58; discussion 59–60. <https://doi.org/10.1007/s10143-008-0161-5>
- Boulton MR, Cusimano MD (2003) Foramen magnum meningiomas: concepts, classifications, and nuances. *Neurosurg Focus* 14:e10. <https://doi.org/10.3171/foc.2003.14.6.10>
- Bruneau M, Cornelius JF, George B (2006) Antero-lateral approach to the V3 segment of the vertebral artery. *Neurosurgery* 58:ONS29–ONS35; discussion ONS29–35. <https://doi.org/10.1227/01.neu.0000193930.74183.42>
- Bruneau M, George B (2008) Foramen magnum meningiomas: detailed surgical approaches and technical aspects at Lariboisiere Hospital and review of the literature. *Neurosurg Rev* 31:19–32; discussion 32–13. <https://doi.org/10.1007/s10143-007-0097-1>
- Bruneau M, George B (2010) Classification system of foramen magnum meningiomas. *J Craniovertebr Junction Spine* 1:10–17. <https://doi.org/10.4103/0974-8237.65476>
- Colli BO, Carlotti-Junior CG, Assirati-Junior JA, Borba LA, Coelho-Junior Vde P, Neder L (2014) Foramen magnum meningiomas: surgical treatment in a single public institution in a developing country. *Arq Neuropsiquiatr* 72:528–537. <https://doi.org/10.1590/0004-282x20140101>
- Crockard HA, Sen CN (1991) The transoral approach for the management of intradural lesions at the craniocervical junction: review of 7 cases. *Neurosurgery* 28:88–97; discussion 97–88. <https://doi.org/10.1097/00006123-199101000-00014>
- Cusimano MD, Faress A, Chang Y, Luong W (2011) Foramen Magnum Meningiomas. In: DeMonte F, Al-Mefty O, McDermott MW (eds) *Al-Mefty's Meningiomas*, 2nd edn. Thieme, New York - Stuttgart, pp 297–309
- Della Puppa A, Rustemi O, Scienza R (2015) The suboccipital midline approach to foramen magnum meningiomas: safety and efficacy in a series of 23 consecutive patients over a 5-year period. *Acta Neurochir (Wien)* 157:1275–1276. <https://doi.org/10.1007/s00701-015-2438-0>
- Dobrowolski S, Ebner F, Lepski G, Tatagiba M (2016) Foramen magnum meningioma: the midline suboccipital subtonsillar approach. *Clin Neurol Neurosurg* 145:28–34. <https://doi.org/10.1016/j.clineuro.2016.02.027>
- Flores BC, Boudreaux BP, Klinger DR, Mickey BE, Barnett SL (2013) The far-lateral approach for foramen magnum meningiomas. *Neurosurg Focus* 35:E12. <https://doi.org/10.3171/2013.10.FOCUS13332>
- George B, Lot G (1995) Anterolateral and posterolateral approaches to the foramen magnum: technical description and experience from 97 cases. *Skull Base Surg* 5:9–19. <https://doi.org/10.1055/s-2008-1058945>
- George B, Lot G, Boissonnet H (1997) Meningioma of the foramen magnum: a series of 40 cases. *Surg Neurol* 47:371–379. [https://doi.org/10.1016/s0090-3019\(96\)00204-2](https://doi.org/10.1016/s0090-3019(96)00204-2)
- George B, Lot G, Velut S, Gelbert F, Mourier KL (1993) [French language Society of Neurosurgery. 44th Annual Congress. Brussels, 8-12 June 1993. Tumors of the foramen magnum]. *Neurochirurgie* 39 Suppl 1:1-89
- Giordano M, Dugoni D, Bertalanffy H (2019) Improving results in patients with foramen magnum meningiomas by translating surgical experience into a classification system and complexity score. *Neurosurg Rev* 42:859–866. <https://doi.org/10.1007/s10143-018-01060-6>
- Goel A, Desai K, Muzumdar D (2001) Surgery on anterior foramen magnum meningiomas using a conventional posterior suboccipital approach: a report on an experience with 17 cases. *Neurosurgery* 49:102–106; discussion 106–107. <https://doi.org/10.1097/00006123-200107000-00016>
- Goldbrunner R, Minniti G, Preusser M, Jenkinson MD, Sallabanda K, Houdart E, von Deimling A, Stavrinou P, Lefranc F, Lund-Johansen M, Moyal EC, Brandsma D, Henriksson R, Soffietti R, Weller M (2016) EANO guidelines for the diagnosis and treatment of meningiomas. *Lancet Oncol* 17:e383–e391. [https://doi.org/10.1016/S1470-2045\(16\)30321-7](https://doi.org/10.1016/S1470-2045(16)30321-7)

31. Guidetti B, Spallone A (1988) Benign extramedullary tumors of the foramen magnum. *Adv Tech Stand Neurosurg* 16:83–120. https://doi.org/10.1007/978-3-7091-6954-4_3
32. Hasseleid BF, Meling TR, Ronning P, Scheie D, Helseth E (2012) Surgery for convexity meningioma: Simpson Grade I resection as the goal: clinical article. *J Neurosurg* 117:999–1006. <https://doi.org/10.3171/2012.9.JNS12294>
33. Hozo SP, Djulbegovic B, Hozo I (2005) Estimating the mean and variance from the median, range, and the size of a sample. *BMC Med Res Methodol* 5:13. <https://doi.org/10.1186/1471-2288-5-13>
34. Islim AI, Mohan M, Moon RDC, Srikandarajah N, Mills SJ, Brodbelt AR, Jenkinson MD (2019) Incidental intracranial meningiomas: a systematic review and meta-analysis of prognostic factors and outcomes. *J Neurooncol* 142:211–221. <https://doi.org/10.1007/s11060-019-03104-3>
35. Kandenwein JA, Richter HP, Antoniadis G (2009) Foramen magnum meningiomas—experience with the posterior suboccipital approach. *Br J Neurosurg* 23:33–39. <https://doi.org/10.1080/02688690802545932>
36. Kano T, Kawase T, Horiguchi T, Yoshida K (2010) Meningiomas of the ventral foramen magnum and lower clivus: factors influencing surgical morbidity, the extent of tumour resection, and tumour recurrence. *Acta Neurochir (Wien)* 152:79–86; discussion 86. <https://doi.org/10.1007/s00701-009-0511-2>
37. Kawashima M, Tanriover N, Rhoton AL Jr, Ulm AJ, Matsushima T (2003) Comparison of the far lateral and extreme lateral variants of the atlanto-occipital transarticular approach to anterior extradural lesions of the craniovertebral junction. *Neurosurgery* 53:662–674; discussion 674–665. <https://doi.org/10.1227/01.neu.0000080070.16099.bb>
38. Lassen B, Helseth E, Ronning P, Scheie D, Johannesen TB, Maehlen J, Langmoen IA, Meling TR (2011) Surgical mortality at 30 days and complications leading to re-craniotomy in 2630 consecutive craniotomies for intracranial tumors. *Neurosurgery* 68:1259–1268; discussion 1268–1259. <https://doi.org/10.1227/NEU.0b013e31820c0441>
39. Lemee JM, Corniola MV, Da Broi M, Joswig H, Scheie D, Schaller K, Helseth E, Meling TR (2019) Extent of resection in meningioma: predictive factors and clinical implications. *Sci Rep* 9:5944. <https://doi.org/10.1038/s41598-019-42451-z>
40. Lemee JM, Corniola MV, Da Broi M, Schaller K, Meling TR (2019) Early postoperative complications in meningioma: predictive factors and impact on outcome. *World Neurosurg* 128:e851–e858. <https://doi.org/10.1016/j.wneu.2019.05.010>
41. Li D, Wu Z, Ren C, Hao SY, Wang L, Xiao XR, Tang J, Wang YG, Meng GL, Zhang LW, Zhang JT (2017) Foramen magnum meningiomas: surgical results and risks predicting poor outcomes based on a modified classification. *J Neurosurg* 126:661–676. <https://doi.org/10.3171/2016.2.JNS152873>
42. Liu JK (2012) Extreme lateral transcondylar approach for resection of ventrally based meningioma of the craniovertebral junction and upper cervical spine. *Neurosurg Focus* 33:1. <https://doi.org/10.3171/2012.V2.FOCUS12143>
43. Lorez M, Nanieva R, Arndt V, Rohrmann S, The NICER working group (2018) Benign and malignant primary brain tumours in the Swiss population (2010–2014). *Schweizer Krebsbulletin* 2:188–196
44. Lynch JC, Temponi V, Emmerich JC, Pereira CE, Gonçalves MB (2013) Foramen magnum meningiomas: to drill or not to drill the occipital condyle? A series of 12 patients. *Surg Neurol Int* 4:73. <https://doi.org/10.4103/2152-7806.112823>
45. Magill ST, Shahin MN, Lucas CG, Yen AJ, Lee DS, Raleigh DR, Aghi MK, Theodosopoulos PV, McDermott MW (2019) Surgical outcomes, complications, and management strategies for foramen magnum meningiomas. *J Neurol Surg B Skull Base* 80:1–9. <https://doi.org/10.1055/s-0038-1654702>
46. Margalit NS, Lesser JB, Singer M, Sen C (2005) Lateral approach to anterolateral tumors at the foramen magnum: factors determining surgical procedure. *Neurosurgery* 56:324–336; discussion 324–336. <https://doi.org/10.1227/01.neu.0000156796.28536.6d>
47. Marin Sanabria EA, Ehara K, Tamaki N (2002) Surgical experience with skull base approaches for foramen magnum meningioma. *Neurol Med Chir (Tokyo)* 42:472–478; discussion 479–480. <https://doi.org/10.2176/nmc.42.472>
48. Mazur MD, Couldwell WT, Cutler A, Shah LM, Brodke DS, Bachus K, Dailey AT (2017) Occipitocervical instability after far-lateral transcondylar surgery: a biomechanical analysis. *Neurosurgery* 80:140–145. <https://doi.org/10.1093/neuros/nyw002>
49. Meling TR, Da Broi M, Scheie D, Helseth E (2018) Meningiomas: skull base versus non-skull base. *Neurosurg Rev* 42:163–173. <https://doi.org/10.1007/s10143-018-0976-7>
50. Meling TR, Da Broi M, Scheie D, Helseth E (2019) Meningiomas: skull base versus non-skull base. *Neurosurg Rev* 42:163–173. <https://doi.org/10.1007/s10143-018-0976-7>
51. Meling TR, Da Broi M, Scheie D, Helseth E (2019) Skull base versus non-skull base meningioma surgery in the elderly. *Neurosurg Rev* 42:961–972. <https://doi.org/10.1007/s10143-018-1005-6>
52. Meling TR, Da Broi M, Scheie D, Helseth E, Smoll NR (2019) Meningioma surgery—are we making progress. *World Neurosurg* 125:e205–e213. <https://doi.org/10.1016/j.wneu.2019.01.042>
53. Meyer FB, Ebersold MJ, Reese DF (1984) Benign tumors of the foramen magnum. *J Neurosurg* 61:136–142. <https://doi.org/10.3171/jns.1984.61.1.0136>
54. Miller CG, van Loveren HR, Keller JT, Pensak M, el-Kalliny M, Tew JM Jr (1993) Transpetrosal approach: surgical anatomy and technique. *Neurosurgery* 33:461–469; discussion 469. <https://doi.org/10.1227/00006123-199309000-00016>
55. Miller E, Crockard HA (1987) Transoral transclival removal of anteriorly placed meningiomas at the foramen magnum. *Neurosurgery* 20:966–968. <https://doi.org/10.1227/00006123-198706000-00026>
56. Moscovici S, Umansky F, Spektor S (2015) "Lazy" far-lateral approach to the anterior foramen magnum and lower clivus. *Neurosurg Focus* 38:E14. <https://doi.org/10.3171/2015.2.FOCUS14784>
57. Nanda A, Vincent DA, Vannemreddy PS, Baskaya MK, Chanda A (2002) Far-lateral approach to intradural lesions of the foramen magnum without resection of the occipital condyle. *J Neurosurg* 96:302–309. <https://doi.org/10.3171/jns.2002.96.2.0302>
58. Oxford Centre for Evidence-based Medicine – levels of evidence. <https://www.cebm.net/2009/06/oxford-centre-evidence-based-medicine-levels-evidence-march-2009/>. Accessed April 6 2020
59. Pamir MN, Kilic T, Ozduman K, Ture U (2004) Experience of a single institution treating foramen magnum meningiomas. *J Clin Neurosci* 11:863–867. <https://doi.org/10.1016/j.jocn.2004.02.007>
60. Park HH, Lee KS, Hong CK (2016) Vertebral artery transposition via an extreme-lateral approach for anterior foramen magnum meningioma or craniocervical junction tumors. *World Neurosurg* 88:154–165. <https://doi.org/10.1016/j.wneu.2015.12.073>
61. Rahme R, Koussa S, Samaha E (2009) C1 arch regeneration, tight cysterna magna, and cervical syringomyelia following foramen magnum surgery. *Surg Neurol* 72:83–85; discussion 85–86. <https://doi.org/10.1016/j.surneu.2008.01.041>
62. Rassi MS, de Oliveira JG, Borba LAB (2017) The transcondylar approach to craniocervical meningiomas. *Neurosurg Focus* 43:V11. <https://doi.org/10.3171/2017.10.FocusVid.17366>
63. Resch KD (1999) Minimally invasive techniques in neurosurgery: the transoral transpharyngeal approach to the brain. *Neurosurg Rev* 22:2–25; discussion 26–27. <https://doi.org/10.1007/s101430050002>

64. Rhoton AL Jr (2000) The far-lateral approach and its transcondylar, supracondylar, and paracondylar extensions. *Neurosurgery* 47: S195–S209. <https://doi.org/10.1097/00006123-200009001-00020>
65. Roberti F, Sekhar LN, Kalavakonda C, Wright DC (2001) Posterior fossa meningiomas: surgical experience in 161 cases. *Surg Neurol* 56:8–20; discussion 20–21. [https://doi.org/10.1016/s0090-3019\(01\)00479-7](https://doi.org/10.1016/s0090-3019(01)00479-7)
66. Salas E, Sekhar LN, Ziyal IM, Caputy AJ, Wright DC (1999) Variations of the extreme-lateral craniocervical approach: anatomical study and clinical analysis of 69 patients. *J Neurosurg* 90:206–219. <https://doi.org/10.3171/spi.1999.90.2.0206>
67. Samii M, Klekamp J, Carvalho G (1996) Surgical results for meningiomas of the craniocervical junction. *Neurosurgery* 39:1086–1094; discussion 1094–1085. <https://doi.org/10.1097/00006123-199612000-00003>
68. Sekhar L, Zeeshan Q (2019) Far lateral approach to anterior foramen magnum meningiomas - When should condyle be drilled. *Neurol India* 67:59–60. <https://doi.org/10.4103/0028-3886.253594>
69. Sen CN, Sekhar LN (1990) An extreme lateral approach to intradural lesions of the cervical spine and foramen magnum. *Neurosurgery* 27:197–204. <https://doi.org/10.1097/00006123-199008000-00004>
70. Shamseer L, Moher D, Clarke M, Ghersi D, Liberati A, Petticrew M, Shekelle P, Stewart LA, Group P-P (2015) Preferred reporting items for systematic review and meta-analysis protocols (PRISMA-P) 2015: elaboration and explanation. *BMJ* 350:g7647. <https://doi.org/10.1136/bmj.g7647>
71. Sharma BS, Gupta SK, Khosla VK, Mathuriya SN, Khandelwal N, Pathak A, Tewari MK, Kak VK (1999) Midline and far lateral approaches to foramen magnum lesions. *Neurol India* 47:268–271
72. Shin H, Barrenechea IJ, Lesser J, Sen C, Perin NI (2006) Occipitocervical fusion after resection of craniovertebral junction tumors. *J Neurosurg Spine* 4:137–144. <https://doi.org/10.3171/spi.2006.4.2.137>
73. Signorelli F, Pisciotto W, Stumpo V, Ciappetta P, Olivi A, Visocchi M (2019) The extreme lateral approach to the craniovertebral junction: an anatomical study. *Acta Neurochir Suppl* 125:175–178. https://doi.org/10.1007/978-3-319-62515-7_26
74. Simpson D (1957) The recurrence of intracranial meningiomas after surgical treatment. *J Neurol Neurosurg Psychiatry* 20:22–39. <https://doi.org/10.1136/jnnp.20.1.22>
75. Srinivas D, Sarma P, Deora H, Beniwal M, Vikas V, Rao K, Chandramouli BA, Somanna S (2019) "Tailored" far lateral approach to anterior foramen magnum meningiomas - the importance of condylar preservation. *Neurol India* 67:142–148. <https://doi.org/10.4103/0028-3886.253609>
76. Talacchi A, Biroli A, Soda C, Masotto B, Bricolo A (2012) Surgical management of ventral and ventrolateral foramen magnum meningiomas: report on a 64-case series and review of the literature. *Neurosurg Rev* 35:359–367; discussion 367–358. <https://doi.org/10.1007/s10143-012-0381-6>
77. Tao C, Liu X, Zhang Y, Liu F, You C (2016) Prognostic factors affecting the surgical outcome of anterolateral benign tumors in the foramen magnum region. *Int J Surg* 33(Pt A):172–176. <https://doi.org/10.1016/j.ijso.2016.08.011>
78. Wang M, Chae R, Joseph S, Vigo V, Winkler E, McDermott MW, El-Sayed IH, Abla AA, Rubio RR (2019) Comparative analysis of the subtonsillar, far-lateral, extreme-lateral, and endoscopic far-medial approaches to the lower clivus: an anatomical cadaver study. *World Neurosurg* 127:e1083–e1096. <https://doi.org/10.1016/j.wneu.2019.04.048>
79. Wang ZY, Xie JC, Ma CC, Liu B, Chen XD, Li ZD, Sun JJ (2004) Microsurgery on foramen magnum meningioma with suboccipital. *Beijing Da Xue Xue Bao Yi Xue Ban* 36:634–636
80. Wells G, Shea B, O'Connell D, Peterson J, Welch V, Losos M, Tugwell P The Newcastle-Ottawa Scale (NOS) for assessing the quality if nonrandomized studies in meta-analyses. . http://www.ohri.ca/programs/clinical_epidemiology/oxford.htm Accessed April 6 2020
81. Wen HT, Rhoton AL Jr, Katsuta T, de Oliveira E (1997) Microsurgical anatomy of the transcondylar, supracondylar, and paracondylar extensions of the far-lateral approach. *J Neurosurg* 87:555–585. <https://doi.org/10.3171/jns.1997.87.4.0555>
82. Wu Z, Hao S, Zhang J, Zhang L, Jia G, Tang J, Xiao X, Wang L, Wang Z (2009) Foramen magnum meningiomas: experiences in 114 patients at a single institute over 15 years. *Surg Neurol* 72: 376–382; discussion 382. <https://doi.org/10.1016/j.surneu.2009.05.006>
83. Yamahata H, Yamaguchi S, Takayasu M, Takasaki K, Osuka K, Aoyama M, Yasuda M, Tokimura H, Kurisu K, Arita K (2016) Exploitation of Simple Classification and Space Created by the Tumor for the Treatment of Foramen Magnum Meningiomas. *World Neurosurg* 87:1–7. <https://doi.org/10.1016/j.wneu.2015.09.022>

Publisher's note Springer Nature remains neutral with regard to jurisdictional claims in published maps and institutional affiliations.