Ischemic Stroke After Tumor Resection in a Patient With Glioblastoma Multiforme

Sara Soliman ¹, Medhat Ghaly ², ¹

1. Internal Medicine, Yale-Waterbury Internal Medicine Residency Program, Waterbury, USA 2. Internal Medicine, Yale School of Medicine, New Haven, USA

Corresponding author: Sara Soliman, saraelhakim7@gmail.com

Abstract

Glioblastoma multiforme (GM) is the most common type of aggressive malignant glioma in the brain or spinal cord and represents 15% of all primary brain tumors among adults. Although ischemic strokes in the setting of an underlying glioma is a rare occurrence, its diagnosis is usually challenging due to the overlapping neurological manifestations with the underlying brain tumor. We report a case of a 58-year-old white male who presented with subacute worsening symptoms of expressive aphasia with focal neurological symptoms, including right-sided extremity motor weakness and intermittent vision spots. Magnetic resonance imaging (MRI) of brain revealed a large 9.5 cm infiltrating mass in the left frontal and temporal lobes, strongly indicative of a primary glioma. The patient underwent resection to confirm diagnosis and remove part of the tumor mass. Pathological examination revealed GM. Expressive aphasia was markedly improved following the surgery; however, on postoperative day 3, the patient developed acute onset of right-sided weakness and sensory deficit. MRI revealed acute left posterior, frontal, and parietal infarct. Unfortunately, recent brain surgery would not allow for intravenous thrombolysis, and, therefore, he was discharged with a plan for outpatient radiation treatment and oral temozolomide chemotherapy.

Categories: Internal Medicine, Neurology, Oncology Keywords: glioma, hemorrhagic stroke, glioblastoma multiforme, thrombolysis

Introduction

Glioblastoma multiforme (GM) is the most common and aggressive primary brain tumor with poor prognosis and resistance to conventional chemotherapy and radiotherapy [1], with approximate postoperative survival time of less than 15 months [2]. The focal neurological symptoms associated with glioma are primarily due to direct brain infiltration, mass effect, and vasogenic edema [3]. Hemorrhagic strokes are common occurrence in glioma patients; nonetheless, ischemic infarcts are extremely rare with only few reported cases [2,4,5]. Due to the similar neurological deficits between an ischemic stroke and the underlying glioma, stroke diagnosis is usually clinically challenging, which could result in late intervention and poor management. Here we present a case of GM with postoperative ischemic stroke in a 58-year-old male. Ischemic stroke should be considered in the differential diagnosis of GM, especially after resection surgery. Given the poor prognosis and perilous complications associated with ischemic stroke and underlying glioma, early diagnosis and prompt management are of utter importance.

Case Presentation

A 58-year-old white male with history of controlled hypertension currently on amlodipine presented with a six-month history of subacute neurologic deficits, including expressive aphasia, right-sided extremity motor weakness, intermittent vision spots, and severe headache. Six weeks prior to presentation, he noted progressive worsening of his symptoms. Clinical examination was significant of expressive aphasia and word-finding difficulty, but no motor or sensory deficits. Magnetic resonance imaging (MRI) of brain revealed a large intra-axial mass infiltrating the left frontal and temporal lobes, measuring 9.5 cm, strongly indicative of primary glioma (Figure 1).

Review began 01/06/2021 Review ended 01/31/2021 Published 02/08/2021

© Copyright 2021

Soliman et al. This is an open access article distributed under the terms of the Creative Commons Attribution License CC-BY 4.0., which permits unrestricted use, distribution, and reproduction in any medium, provided the original author and source are credited.

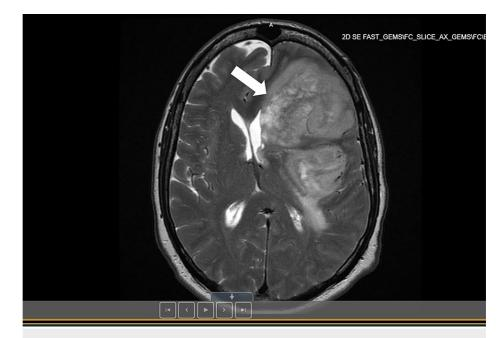

FIGURE 1: MRI of the brain reveals a large 9.5 cm infiltrating intra-axial mass in the left frontal and temporal lobe with 13 mm midline shift from left to right (indicated with a white arrow).

He was started on 4 mg intravenous (IV) dexamethasone every 6 hours to reduce mass effect and vasogenic edema. Levetiracetam (1 g/day) was also given for seizure prophylaxis. Subsequently, he underwent left craniotomy and resection of left frontal tumor. Postoperative MRI revealed partial resection of the tumor with decreased mass effect, resulting in diminished midline shift to 9 mm compared to 13 mm preoperatively (Figure 2). At this time, there was no indication of acute ischemic injury. Pathological examination confirmed GM.

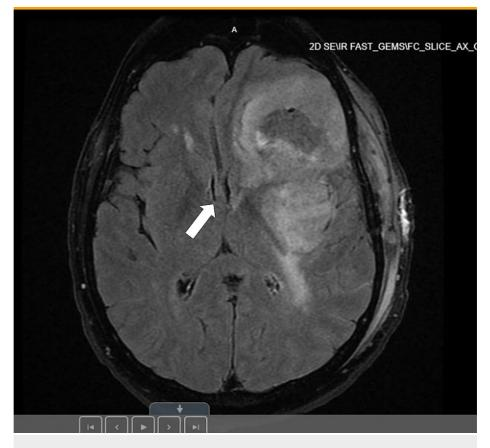

FIGURE 2: MRI of the brain demonstrates post partial resection of the large left frontotemporal tumor, with decreased peripheral contrast enhancement and decreased mass effect, resulting in diminished midline shift from left to right (denoted by a white arrow), now measuring 9 mm, compared to 13 mm preoperatively.

Postoperatively, there was initial worsening of neurological deficits, specifically expressive aphasia, followed by significant improvement. On postoperative day 3, the patient developed acute onset of right-sided hemiparesis with marked aphasia. MRI of brain showed acute left posterior, frontal, and parietal infarct (Figure 3). Given the recent brain surgery and underlying malignancy, the patient was not candidate for IV thrombosis with plasminogen tissue activator (tPA). Patient was discharged with a plan to start Stupp protocol of temozolomide and concomitant radiotherapy [6].

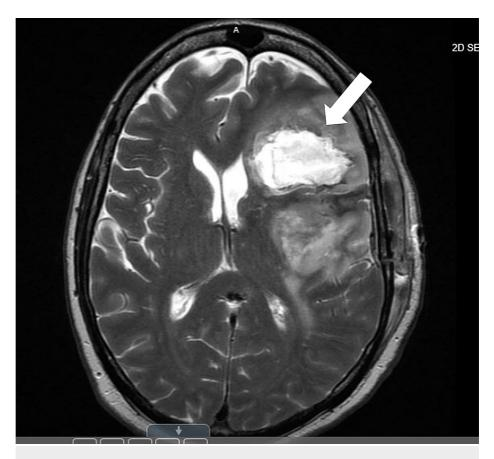

FIGURE 3: MRI of the brain reveals acute left posterior, frontal, and parietal infarct status post a recent partial resection of the left frontotemporal lobe tumor (indicated with a white arrow)

Discussion

When compared to the various types of brain tumors, glioma is associated with the highest mortality rate, a rarely curable form, resistant to chemotherapy and radiotherapy, and has unfavorable prognosis [7]. Additionally, glioma and other brain tumors are risk factors for acute ischemic infarction and the opposite was also shown to be true [8,9]. It has been estimated that one in seven to eight patients with ischemic stroke have a known or hidden cancer [7]. Ischemic stroke patients typically develop brain tumor, mostly glioma, due to changes imposed by ischemia and hypoxia on the functional and metabolic state of the cell [9]. On the other hand, proliferating cell mass, metastasis, and general prothrombotic tendency associated with tumor increase the risk of developing ischemic infarcts [7].

There are several proposed mechanisms explaining the reasons of co-occurrence of ischemic infarct with brain tumors, particularly glioma. The most prevalent mechanism highlights the predisposition of both conditions to hypoxia [10-12]. For instance, cerebral ischemia causes obstruction of blood vessels and predisposes to hypoxia [12], whereas highly proliferating malignant mass has hypoxic core due to the increased demand of oxygen by the rapidly dividing cells [13]. Other potential mechanisms were proposed to be involved in the interplay between the two processes, such as astrocyte activation [14], reactive gliosis [15], angiogenesis, and other changes in tumor microenvironment [16], which are all primarily triggered by the cerebral ischemia as a consequence of glioma development [7]. Furthermore, the repeated resection procedures during glioma management increase the risk of ischemic injuries [7-10]. In a relevant study of 66 patients with ischemic stroke and underlying brain tumor, half of the population developed ischemic infarction as an acute operative complication [4]. Treatment modalities of glioma were also demonstrated to pose a risk for ischemic strokes. Remarkably, radiation-induced vasculopathy accelerates atherosclerosis and increases the risk of ischemic strokes, especially when combined with anti-angiogenic chemotherapy. Higher incidence of ischemic stroke and intracranial hemorrhage was also shown to be associated with the use of the anti-angiogenic agent bevacizumab as an adjuvant to radiotherapy in the treatment of recurrent glioma [17].

In addition to the tumor-related mechanism that could be involved in the development of stroke in glioma patients, conventional stroke mechanisms could also play a role in stroke etiology [10]. Therefore, there has been a controversy in stroke characteristics in tumor patients and a clinical challenge in the early diagnosis

and management of the associated infarction. Given the overlapping neurological manifestations between glioma and stroke, MRI proved to be the best modality to reveal ischemia in the setting of glioblastoma as tumor cells will probably mask any changes on computed tomography (CT) [5].

Management of ischemic stroke in the setting of underlying brain tumor was also found to be clinically challenging. Although some studies recommended the use of tPA, tumor complications usually impose constraints on the thrombolysis procedure [18]. The presence of an intracranial neoplasm is generally considered a contraindication to IV thrombolysis [19], and hence very limited data exist on the use of thrombolysis in the management of stroke patients with brain tumors [20]. A relevant study reported that one of two glioblastoma patients who received thrombolysis developed intracranial hemorrhage, which is likely due to the higher propensity associated with glioma for spontaneous bleeding [20]. It is also worth mentioning that the diagnosis of both cases with glioblastoma in this particular case was not confirmed at the time of presentation, and seizures were attributed to cerebral ischemia, and thrombolysis was, therefore, the first choice in management of the acute ischemia.

Due to the clinical challenges in the early diagnosis of ischemic stroke in glioma patients, diagnosis is likely to be delayed beyond the thrombolysis window. Nevertheless, and in case of early finding of stroke, it will be important to consider the potential benefit of thrombolysis in reducing death or major disability, and at the same time weighing the possible risk of developing hemorrhage and other complications, especially if contradictions are inevitable due to the underlying tumor.

Conclusions

We present a rare case of ischemic stroke in the setting of an underlying GM. Diagnosis and management of such cases can be challenging due to the overlapping clinical manifestations. Infarctions are likely to develop as an acute postoperative complication of resection. Physicians should always consider the possibility of postoperative stroke when examining MRI after surgery. Weighing benefits and risks of thrombolysis in stroke treatment is crucial due to the inevitable risk of intracranial bleeding. Early diagnosis and prompt intervention are of paramount importance due to the detrimental complications and poor prognosis of cerebral ischemia.

Additional Information

Disclosures

Human subjects: Consent was obtained or waived by all participants in this study. Conflicts of interest: In compliance with the ICMJE uniform disclosure form, all authors declare the following: Payment/services info: All authors have declared that no financial support was received from any organization for the submitted work. Financial relationships: All authors have declared that they have no financial relationships at present or within the previous three years with any organizations that might have an interest in the submitted work. Other relationships: All authors have declared that there are no other relationships or activities that could appear to have influenced the submitted work.

References

- Goodenberger ML, Jenkins RB: Genetics of adult glioma. Cancer Genet. 2012, 205:613-621. 10.1016/j.cancergen.2012.10.009
- Hadziahmetovic M, Shirai K, Chakravarti A: Recent advancements in multimodality treatment of gliomas. Future Oncol. 2011, 7:1169-1183. 10.2217/fon.11.102
- Lin ZX: Glioma-related edema: new insight into molecular mechanisms and their clinical implications. Chin J Cancer. 2013, 32:49-52. 10.5732/cjc.012.10242
- Kreisl TN, Toothaker T, Karimi S, DeAngelis LM: Ischemic stroke in patients with primary brain tumors . Neurology. 2008, 70:2314-2320. 10.1212/01.wnl.0000314648.82924.6f
- Lasocki A, Gaillard F: Ischaemic stroke in the setting of glioblastoma: a case series and review of the literature. Neuroradiol J. 2016, 29:155-159. 10.1177/1971400916639603
- Stupp R, Mason WP, van den Bent MJ, et al.: Radiotherapy plus concomitant and adjuvant temozolomide for glioblastoma. N Engl J Med. 2005, 352:987-996. 10.1056/NEJMoa043330
- Ghosh MK, Chakraborty D, Sarkar S, Bhowmik A, Basu M: The interrelationship between cerebral ischemic stroke and glioma: a comprehensive study of recent reports. Sig Transduct Target Ther. 2019, 4:42. 10.1038/s41392-019-0075-4
- Zaorsky N, Zhang Y, Tchelebi L, Mackley HB, Chinchilli VM, Zacharia BE: Stroke among cancer patients. Nat Commun. 2019, 10:5172. 10.1038/s41467-019-13120-6
- Chih-Wei Chen CW, Cheng TJ, Ho CH, et al.: Increased risk of brain cancer incidence in stroke patients: a clinical case series, population-based and longitudinal follow-up study. Oncotarget. 2017, 8:108989-108999. 10.18632/oncotarget.22480
- Chen H, Cebula H, Schott R, Dietemann JL, Froelich S: Glioblastoma multiforme presenting with ischemic stroke: case report and review of the literature. J Neuroradiol. 2011, 38:304-307. 10.1016/j.neurad.2011.01.008
- 11. Thiepold AL, Luger S, Wagner M, et al.: Perioperative cerebral ischemia promote infiltrative recurrence in glioblastoma. Oncotarget. 2015, 6:14537-14544. 10.18632/oncotarget.3994
- 12. Sondergaard KL, Hilton DA, Penney M, Ollerenshaw M, Demaine AG: Expression of hypoxia-inducible factor

1alpha in tumours of patients with glioblastoma. Neuropathol Appl Neurobiol. 2002, 28:210-217. 10.1046/j.1365-2990.2002.00391.x

- Monteiro AR, Hill R, Pilkington GJ, Madureira PA: The role of hypoxia in glioblastoma invasion . Cells. 2017, 6:45. 10.3390/cells6040045
- 14. Molofsky AV, Krenick R, Ullian EM, et al.: Astrocytes and disease: a neurodevelopmental perspective. Genes Dev. 2012, 26:891-907. 10.1101/gad.188326.112
- Huang L, Wu ZB, ZhuGe Q, et al.: Glial scar formation occurs in the human brain after ischemic stroke. Int J Med Sci. 2014, 11:344-348. 10.7150/ijms.8140
- Schiffer D, Annovazzi L, Casalone C, Corona C, Mellai M: Glioblastoma: microenvironment and niche concept. Cancers (Basel). 2018, 11:5. 10.3390/cancers11010005
- Fraum TJ, Kreisl TN, Sul J, Fine HA, Iwamoto FM: Ischemic stroke and intracranial hemorrhage in glioma patients on antiangiogenic therapy. J Neurooncol. 2011, 105:281-289. 10.1007/s11060-011-0579-4
- Murthy SB, Moradiya Y, Shah S, Shastri A, Bershad EM, Suarez JI: In-hospital outcomes of thrombolysis for acute ischemic stroke in patients with primary brain tumors. J Clin Neurosci. 2015, 22:474-478. 10.1016/j.jocn.2014.09.016
- Powers WJ, Rabinstein AA, Ackerson T, et al.: Guidelines for the early management of patients with acute ischemic stroke: 2019 update to the 2018 guidelines for the early management of acute ischemic stroke: a guideline for healthcare professionals from the American Heart Association/American Stroke Association. Stroke. 2019, 50:e344-e418. 10.1161/STR.00000000000211
- 20. Etgen T, Steinich I, Gsottschneider L: Thrombolysis for ischemic stroke in patients with brain tumors . J Stroke Cerebrovasc Dis. 2014, 23:361-366. 10.1016/j.jstrokecerebrovasdis.2013.05.004